

VILEX Ankle Fracture Fixation

ALPHALOK™ ANKLEFX

CASE STUDY



Pre-Op

Patient presents with SAD Ankle Fracture with marginal tibial impaction.



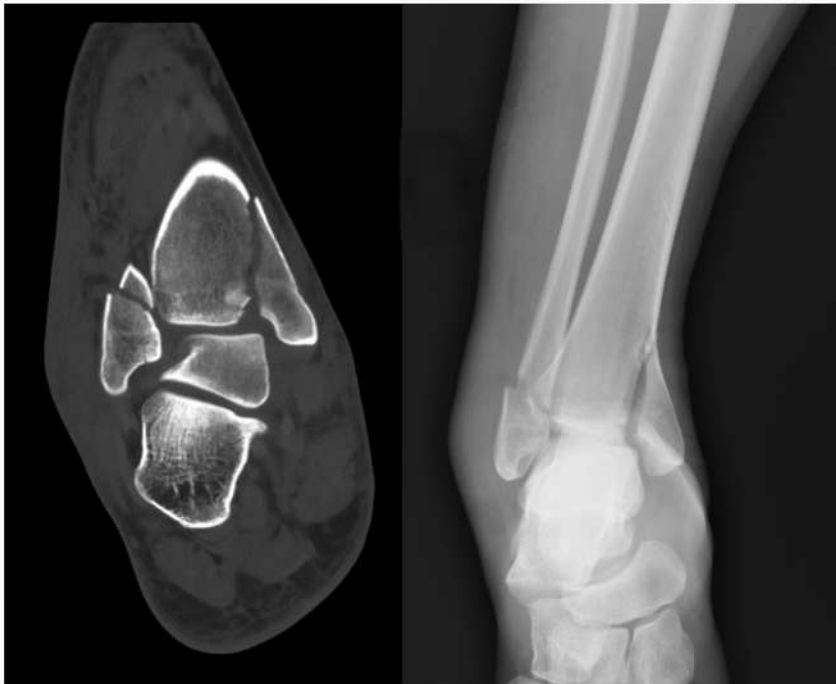

Dr. Spencer Monaco
DPM, FACFAS

Kennett Square, PA

Dr. Spencer Monaco, DPM, FACFAS, is a paid consultant for Vilex, LLC. Vilex provided financial support for this case study.

These results are specific to this individual only. Individual results and activity levels after surgery vary and depend on many factors including age, weight, and prior activity levels. There are risks and recovery times associated with surgery, and there are certain individuals who should not undergo surgery.

This case study is a publication of Vilex, LLC.

Post-Op

Hockey Stick Anteromedial Approach with Medial Antiglide Plate. Lateral Approach with Anterior Lateral Plate.



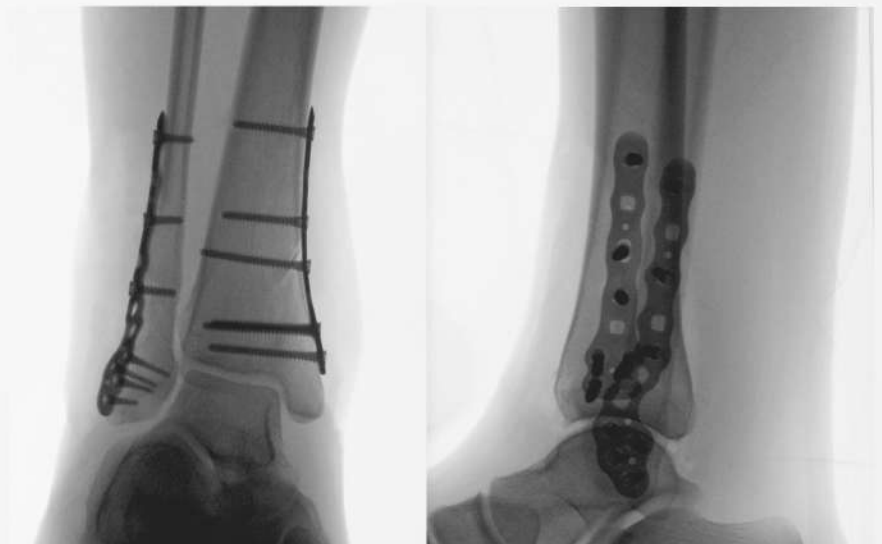

VILEX Ankle Fracture Fixation

ALPHALOK™ ANKLEFX

CASE STUDY



Patient History

69 YO M S/P a fall on ice suffering a right distal fibula fracture.

Gravity stress test showed medial clear space widening.

PMH only positive for GERD.

Pre-Op

Discussed surgical stabilization to included ORIF of the distal fibula and distal syndesmosis.



Dr. Adam Short, MD

Knoxville, TN

Dr. Adam Short, MD, is a paid consultant for Vilex, LLC. Vilex provided financial support for this case study.

These results are specific to this individual only. Individual results and activity levels after surgery vary and depend on many factors including age, weight, and prior activity levels. There are risks and recovery times associated with surgery, and there are certain individuals who should not undergo surgery.

This case study is a publication of Vilex, LLC.



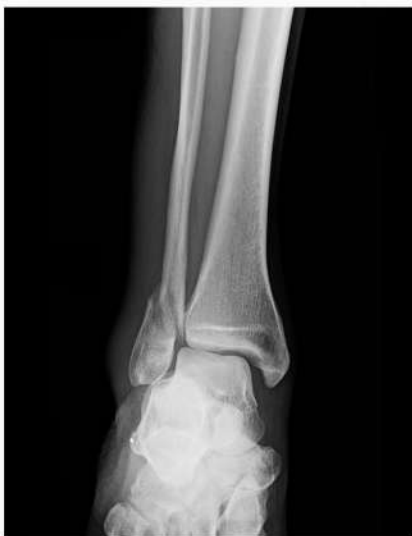

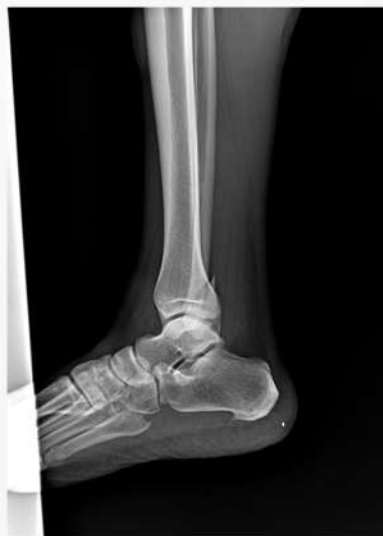

Post-Op

Anterior Lateral Fibula Plate

- 3.5mm Lag Screw
- 75mm Plate
- 3.5mm Cortical Screws

