# ANALIZATORUL OLFACTIV



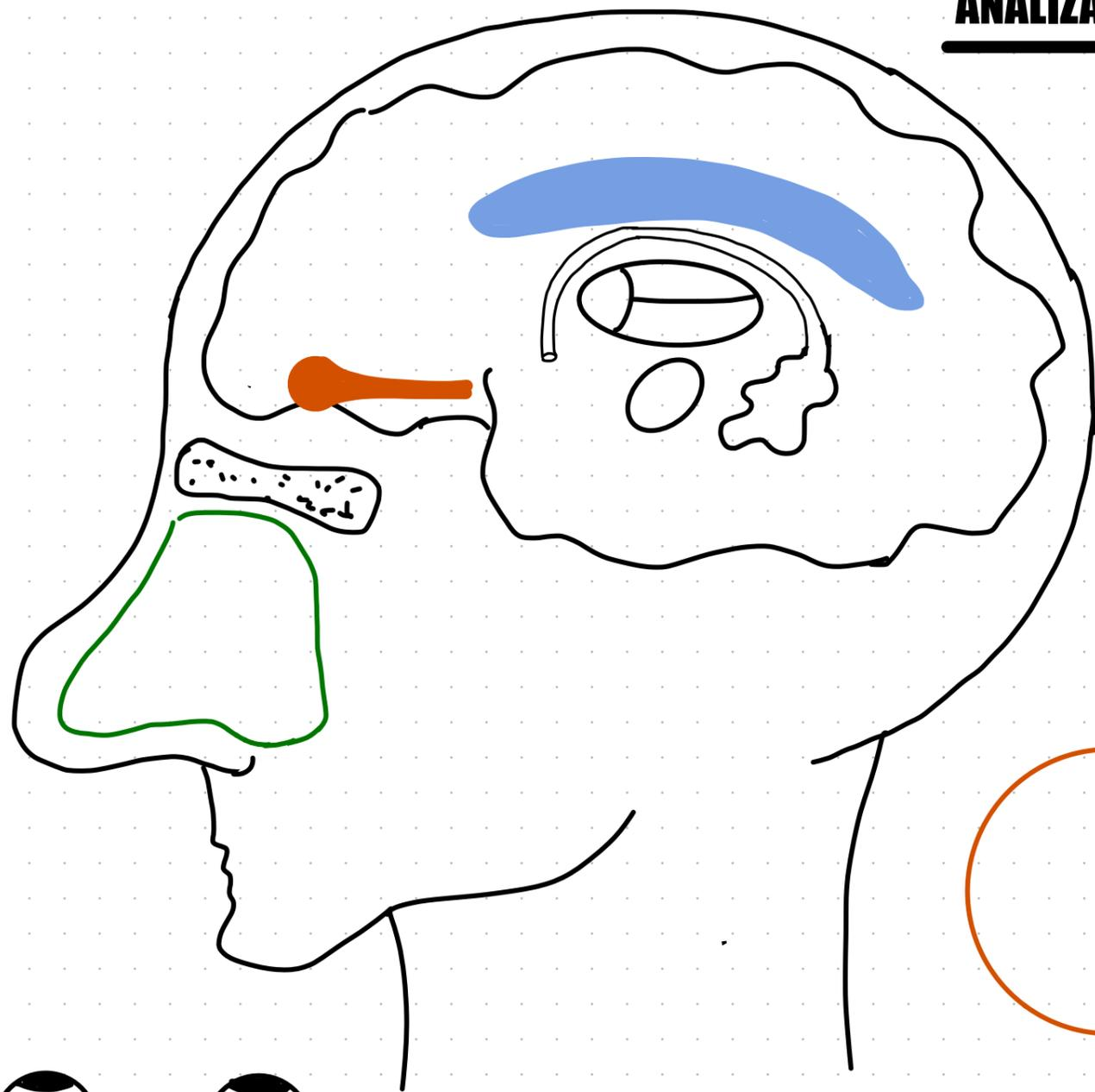

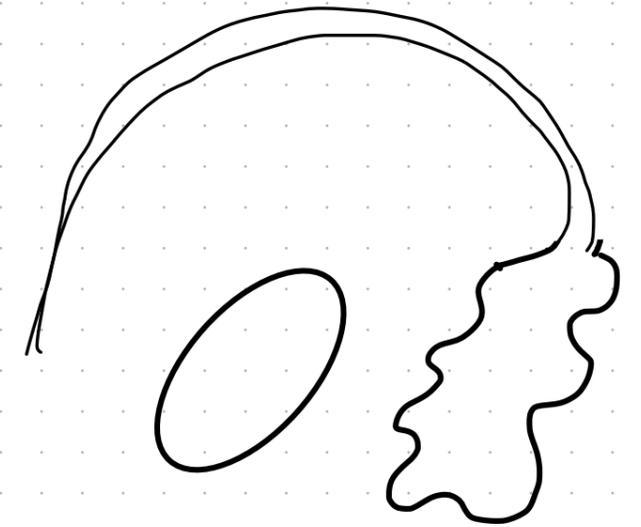

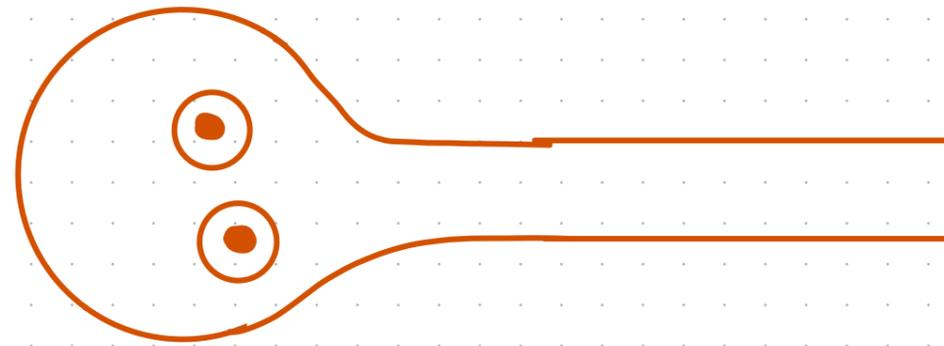

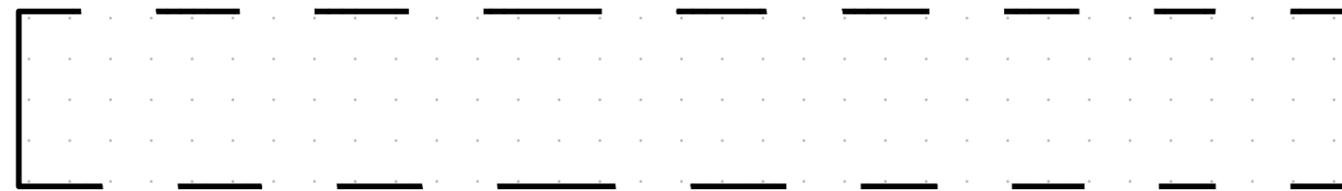

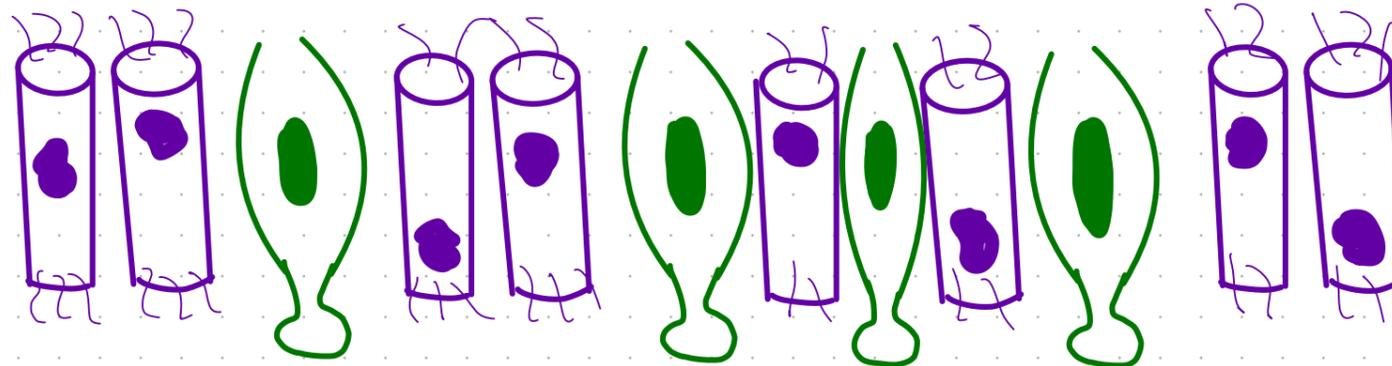

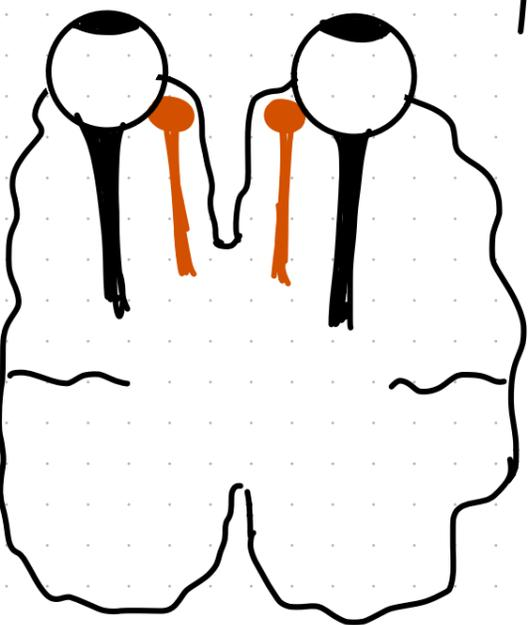

**ANALIZATOR GUSTATIV**



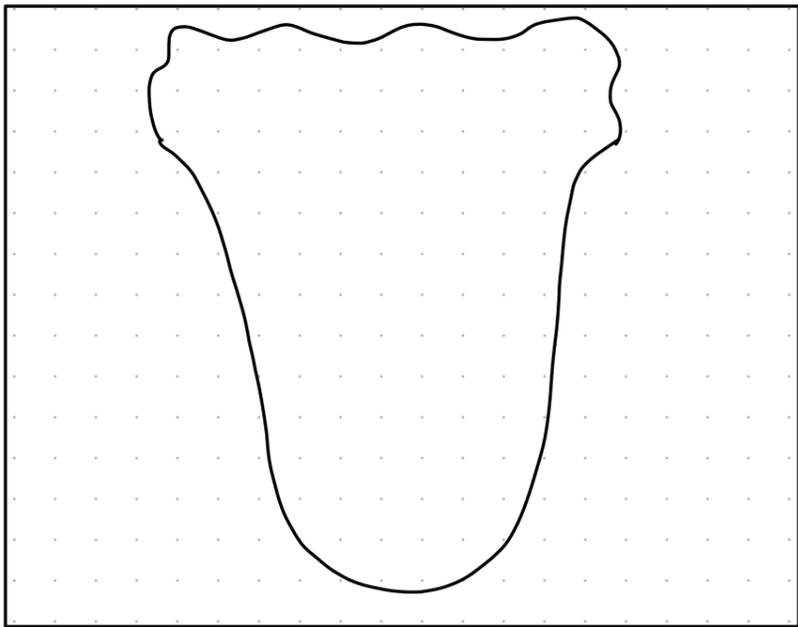

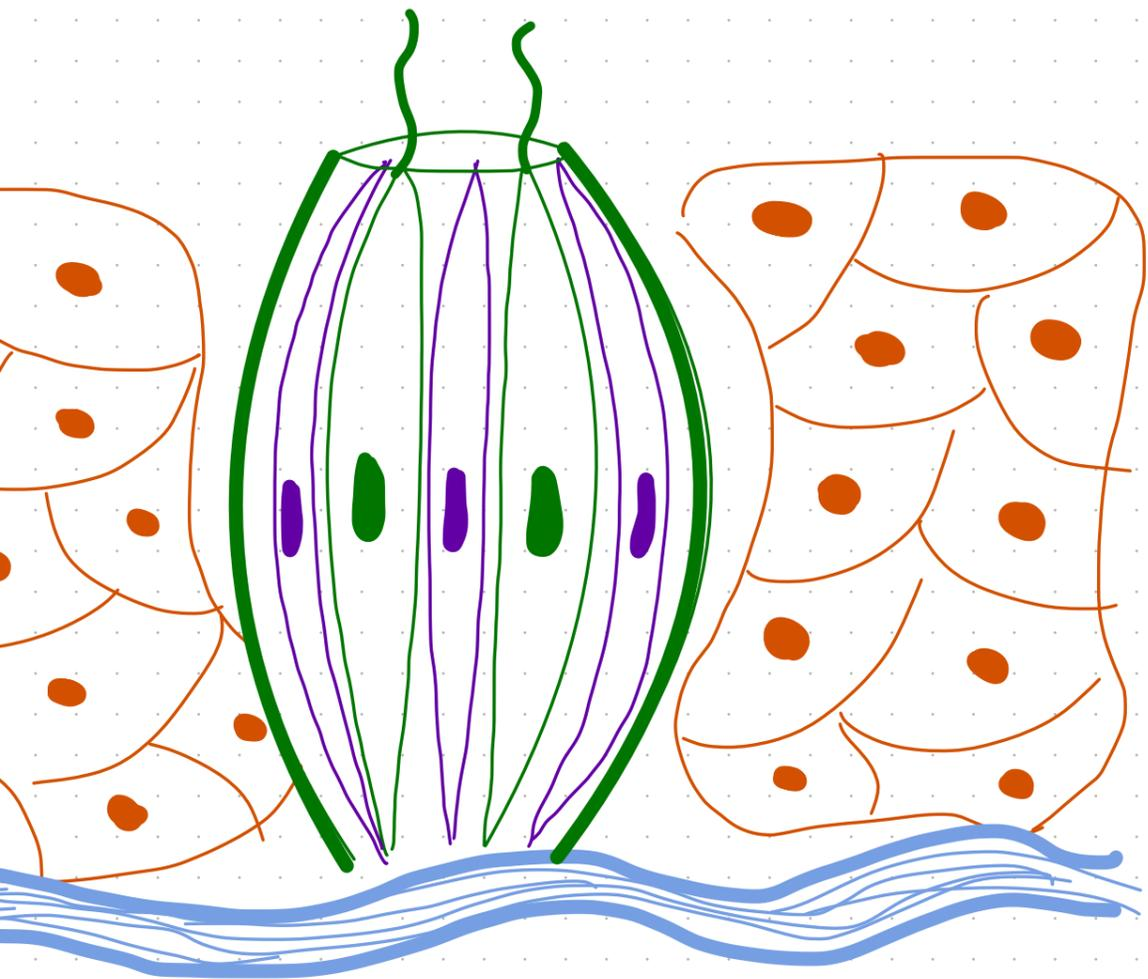

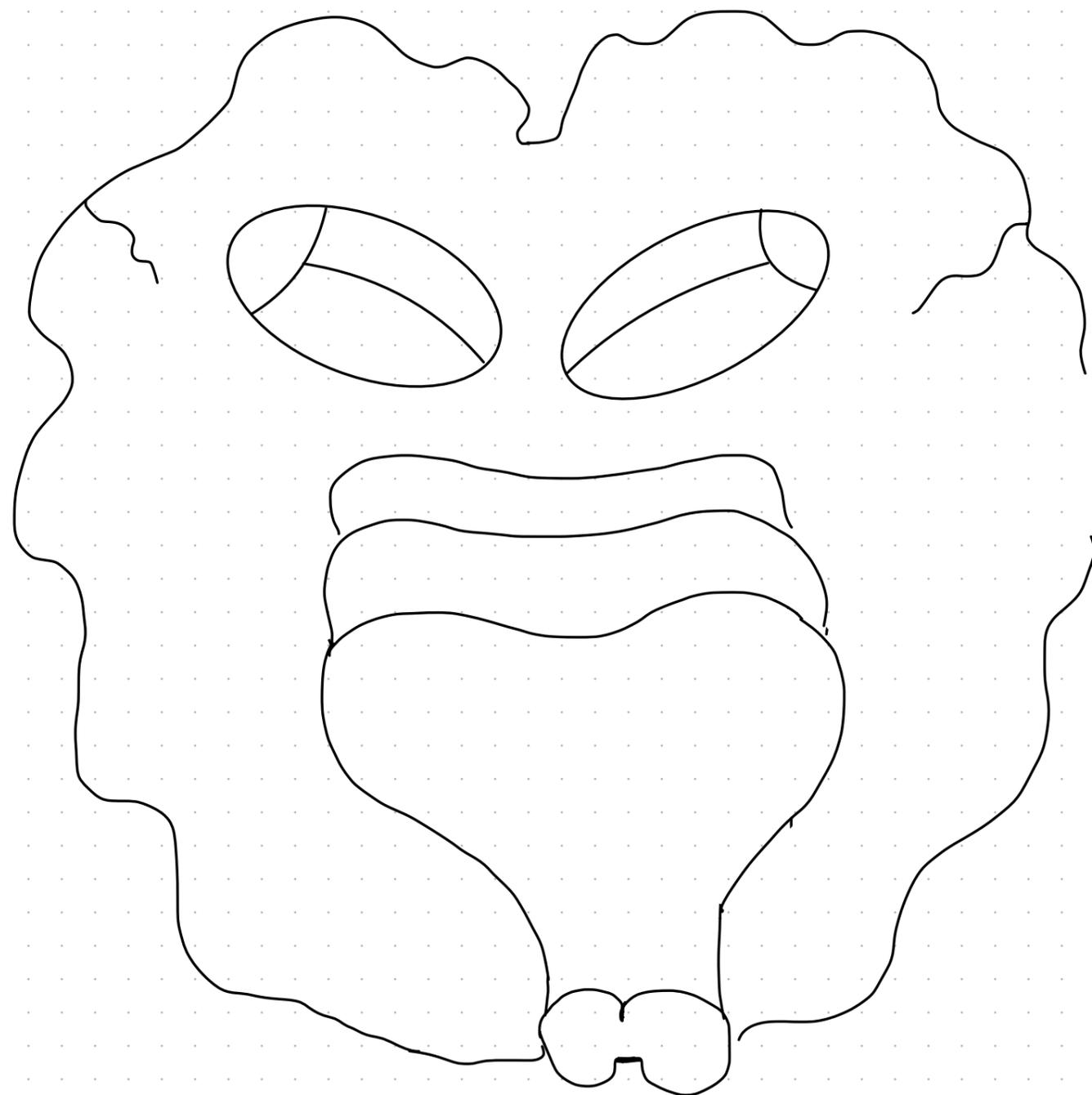

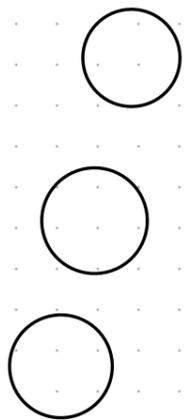

# ANALIZATOR VIZUAL

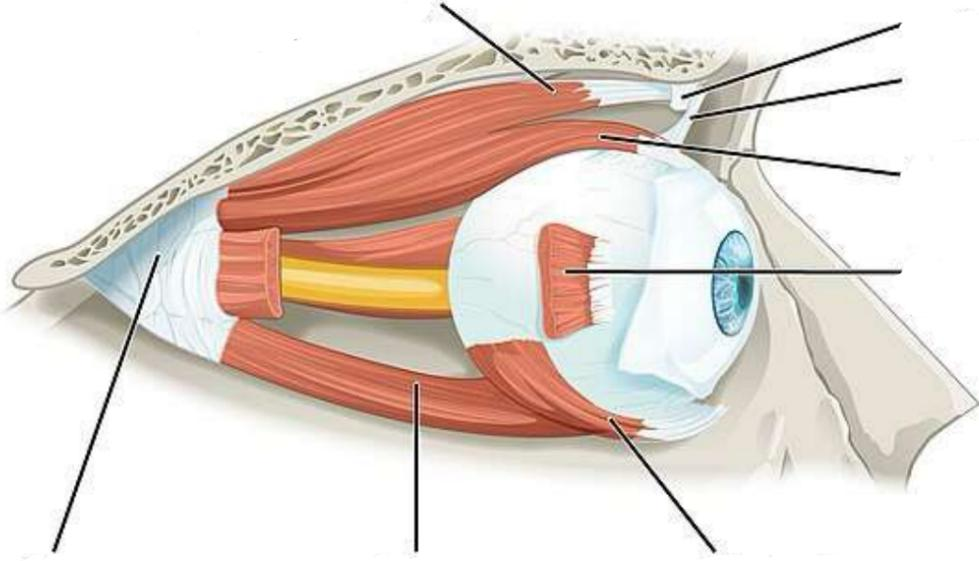

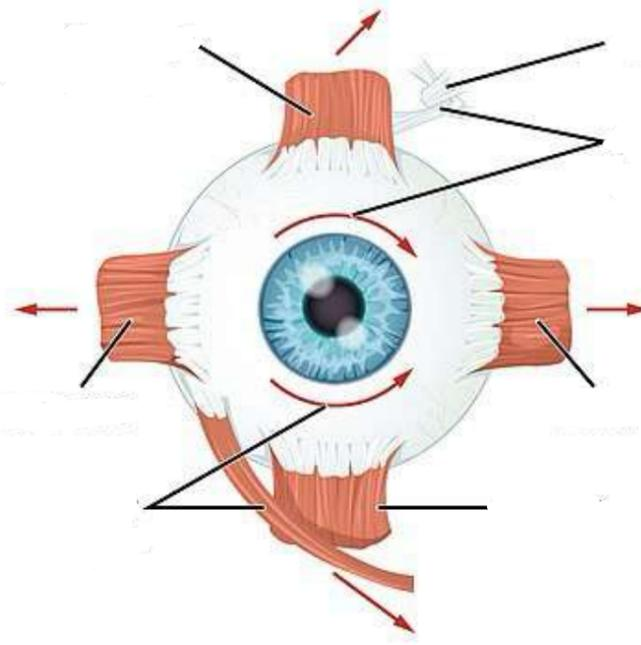

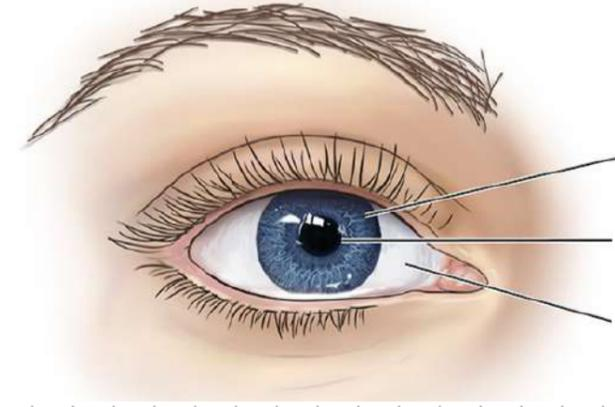

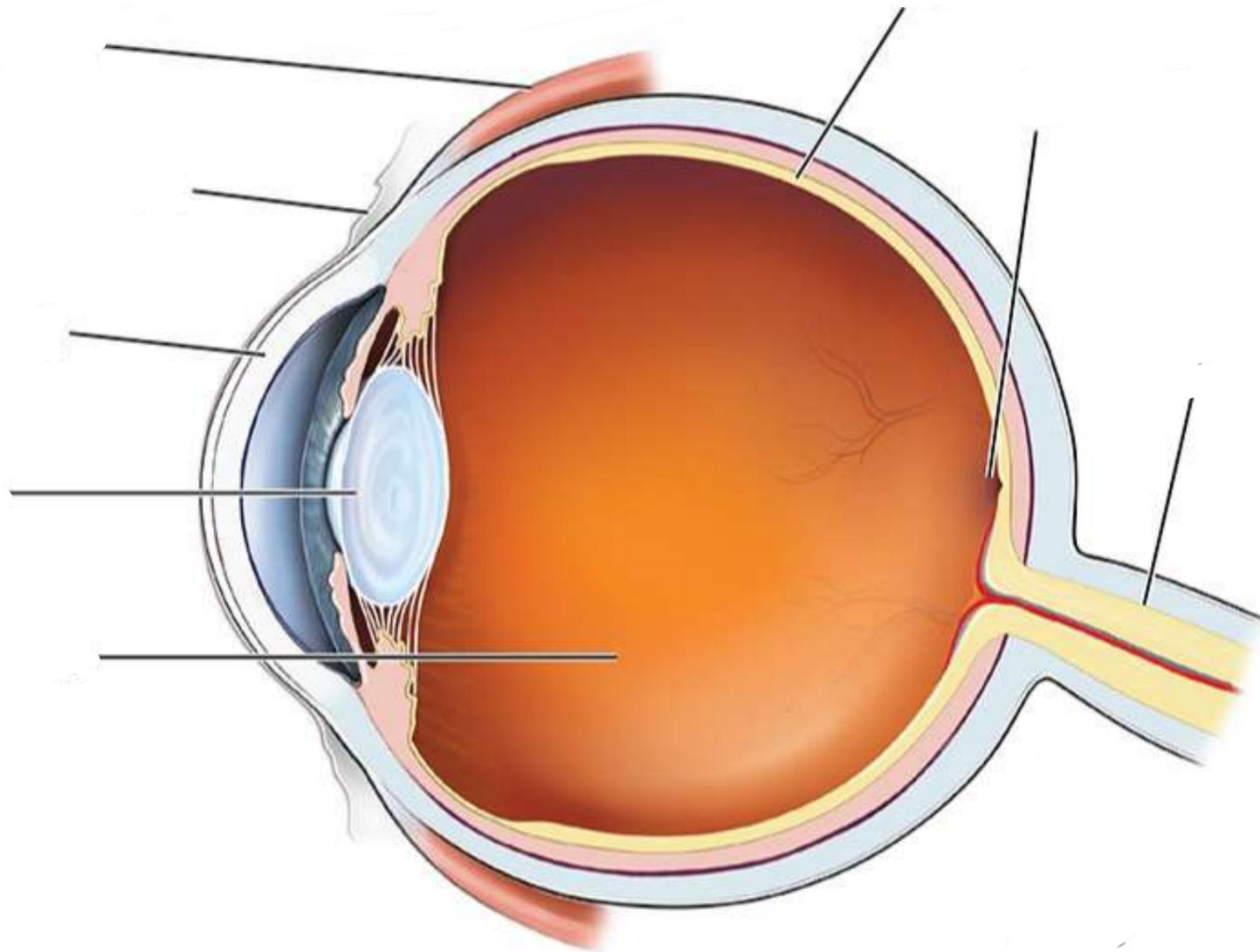

# STRATURI RETINĂ

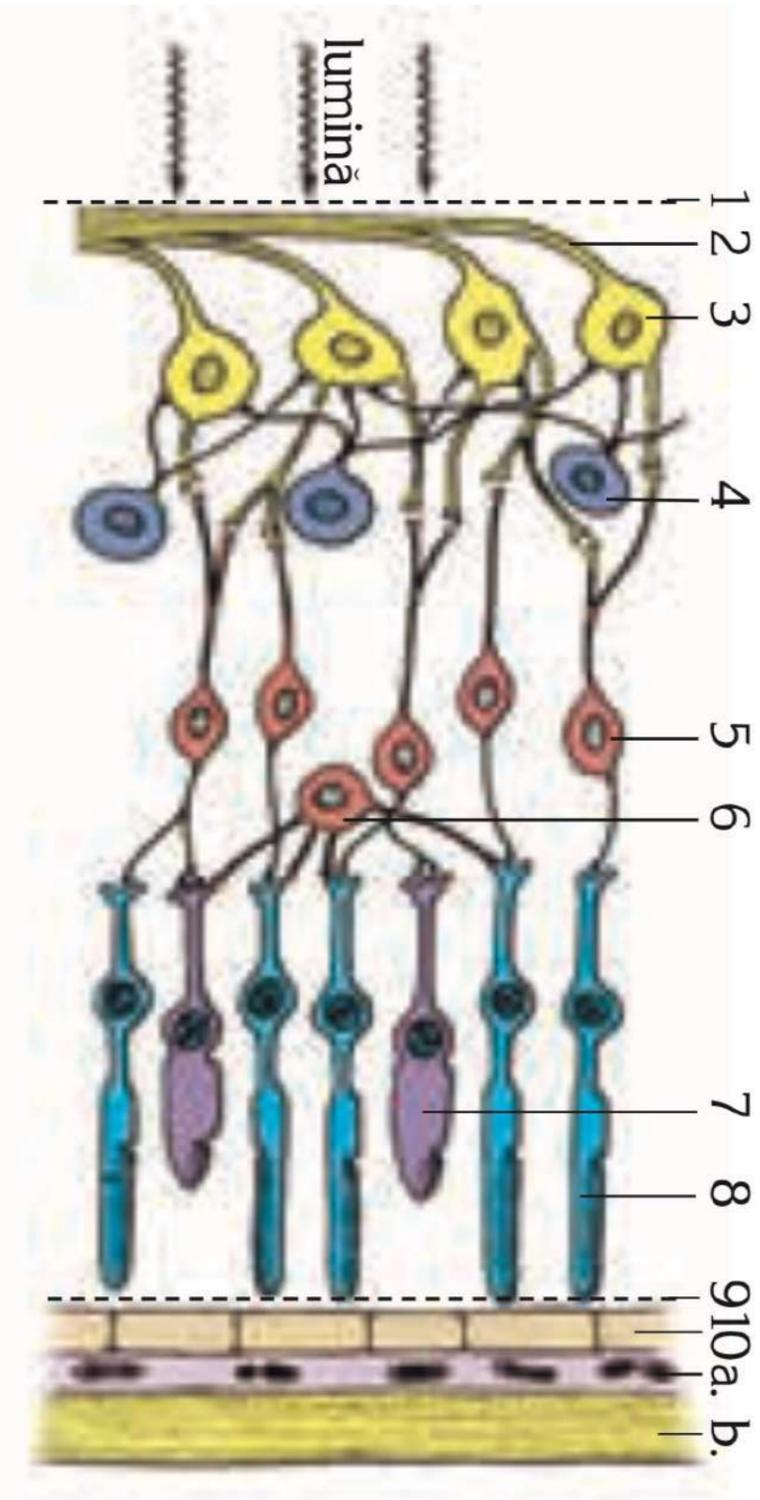

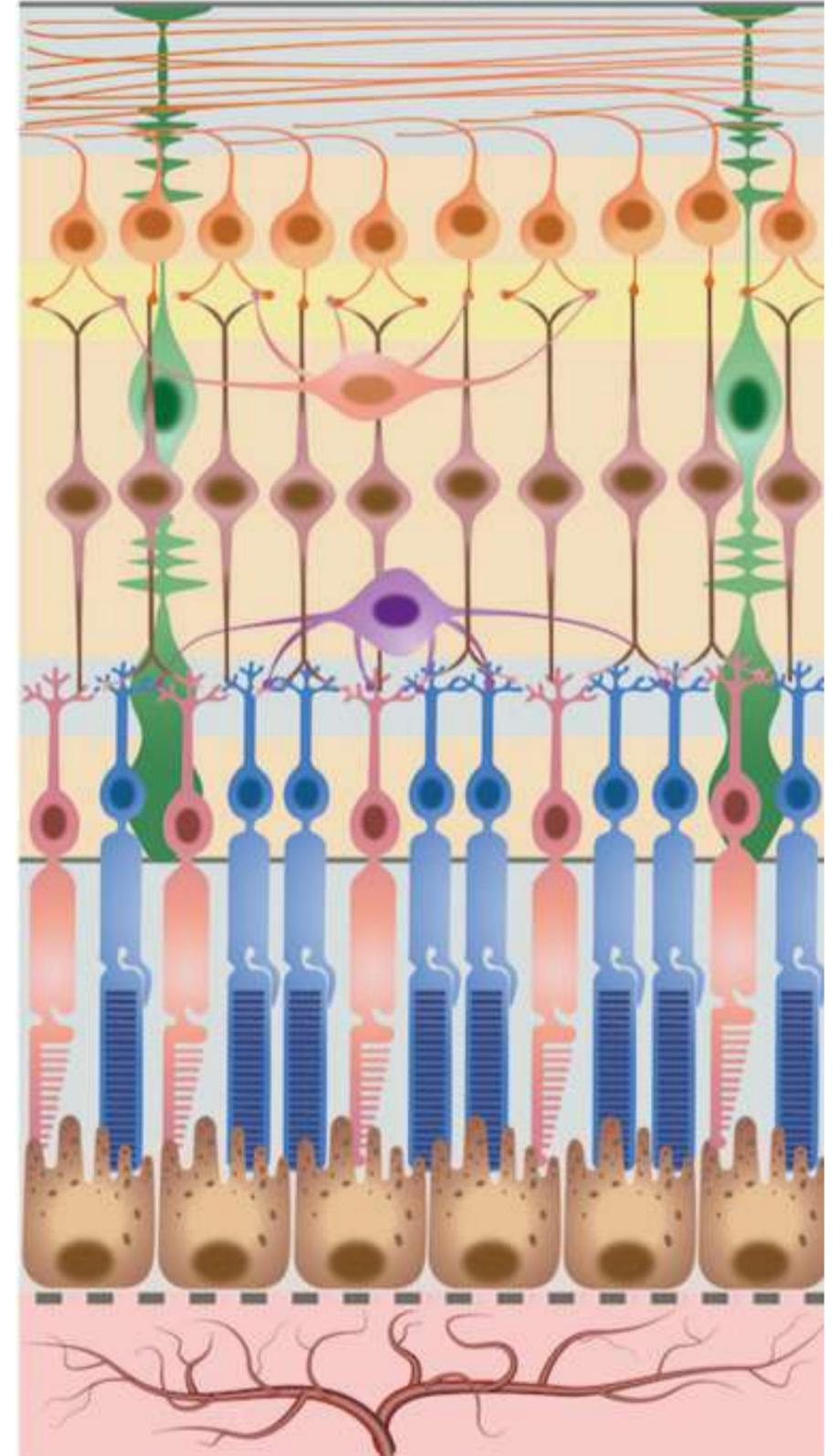

# ANALIZATOR ACUSTICO-VESTIBULAR





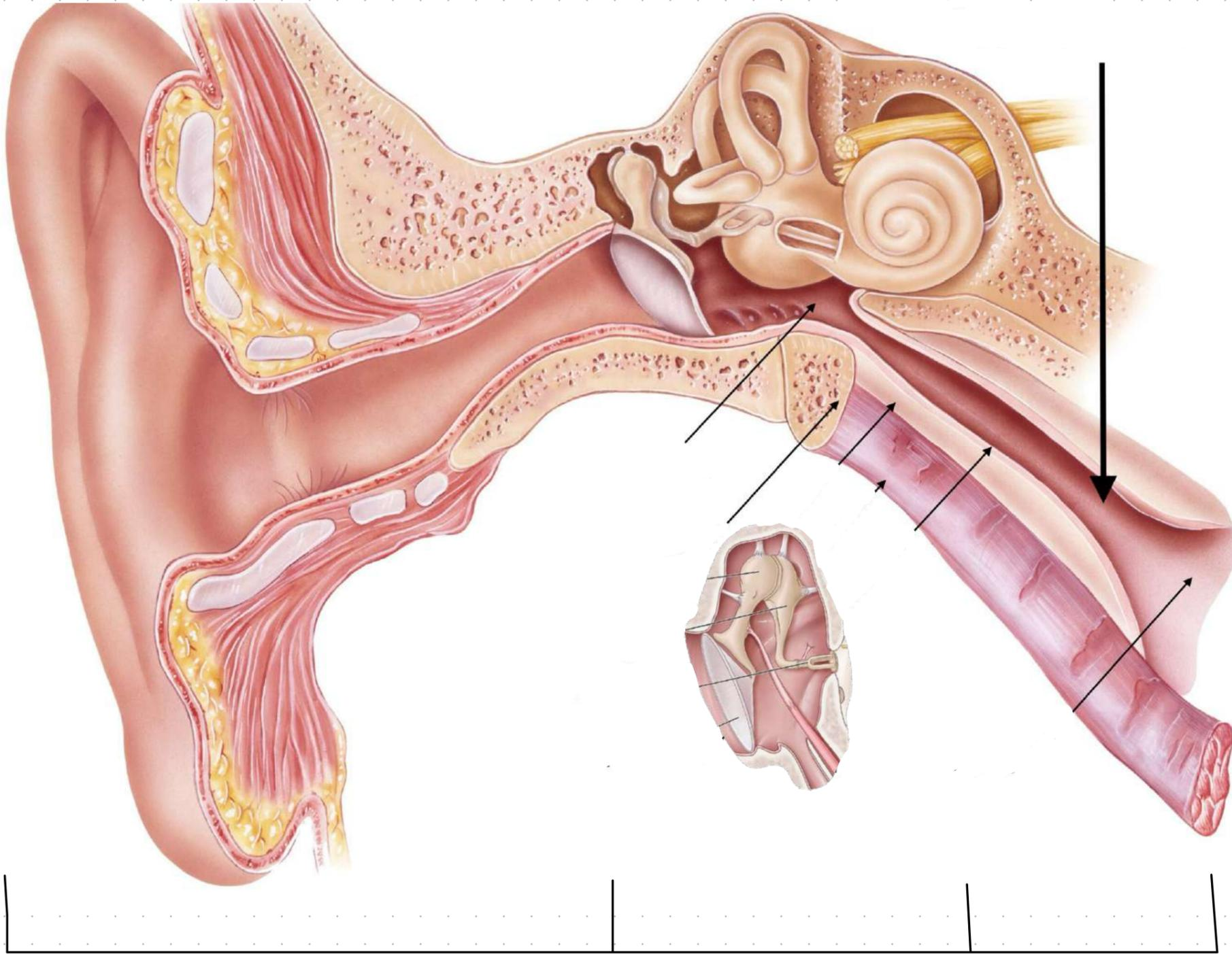

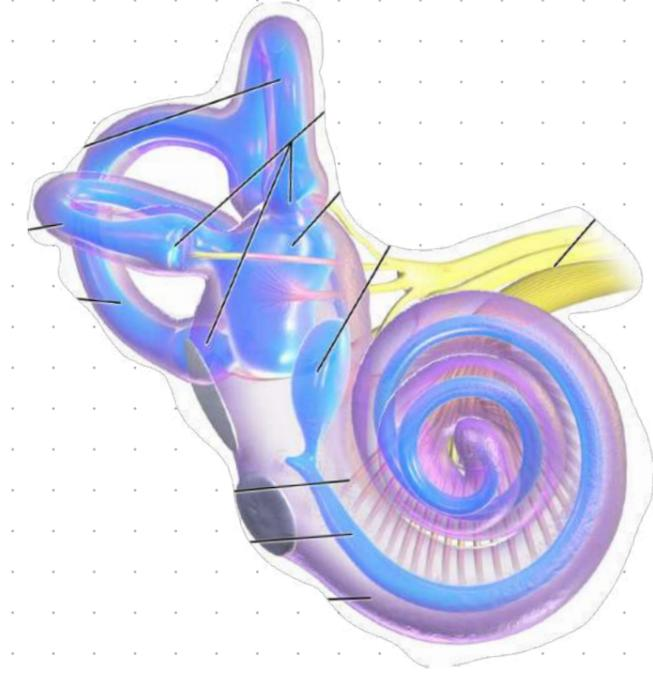

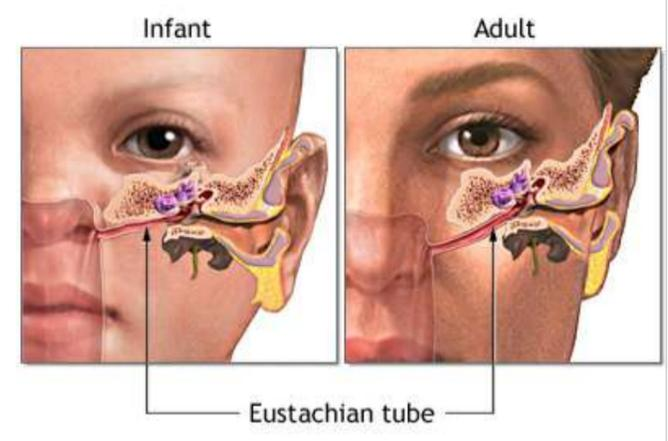

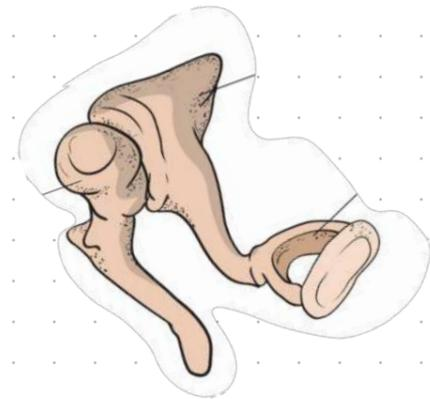

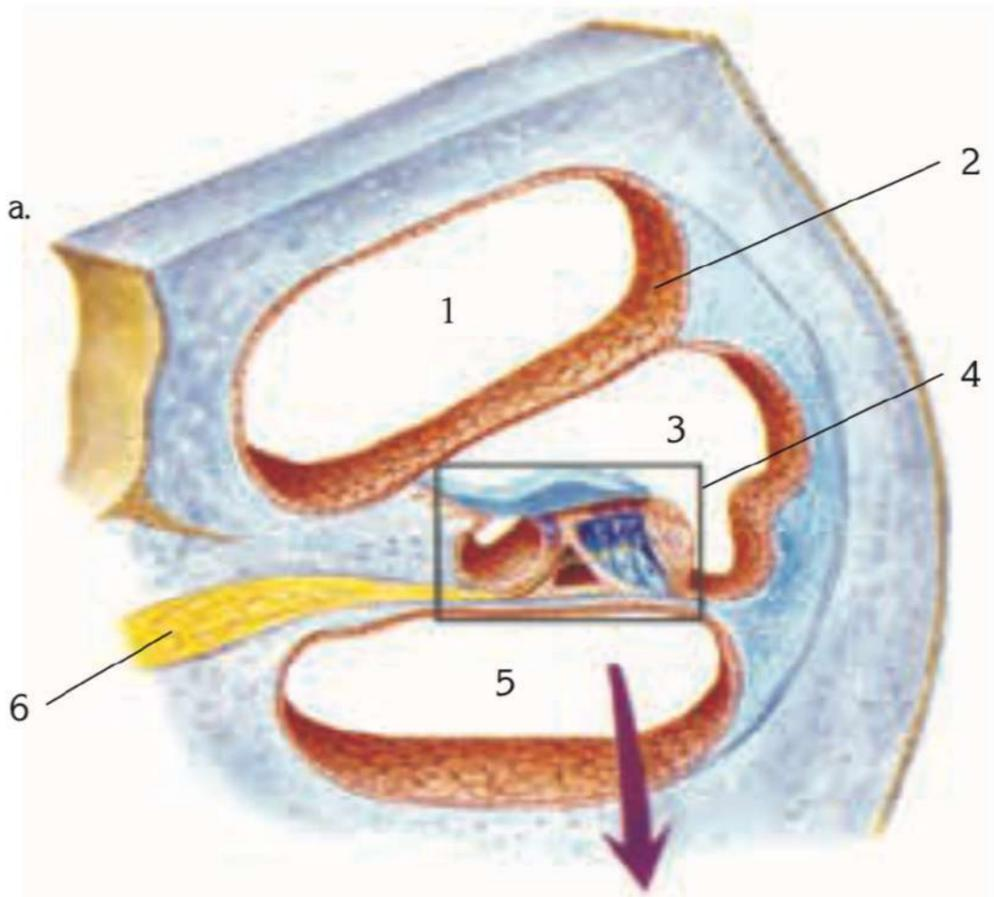

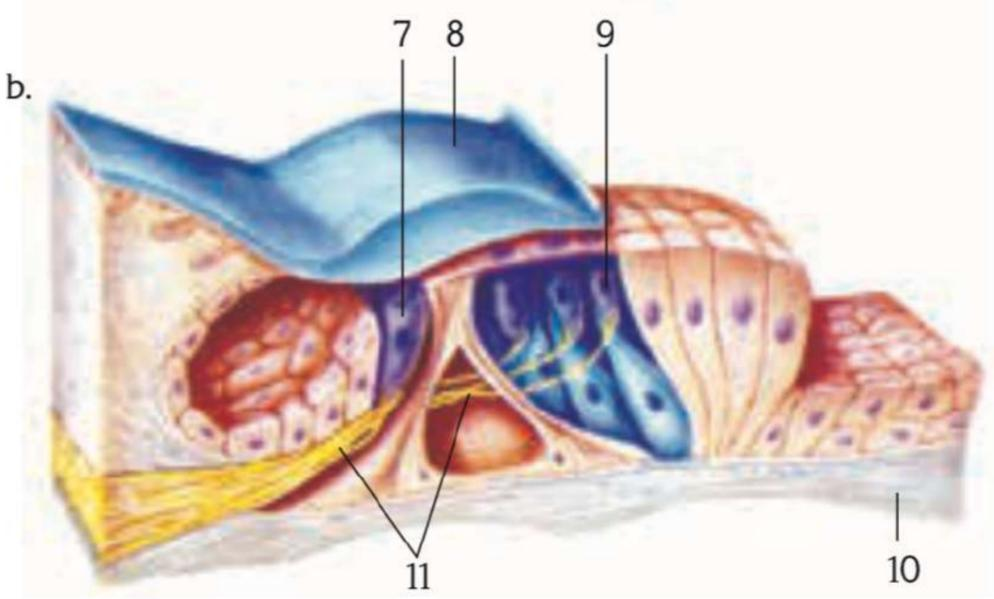

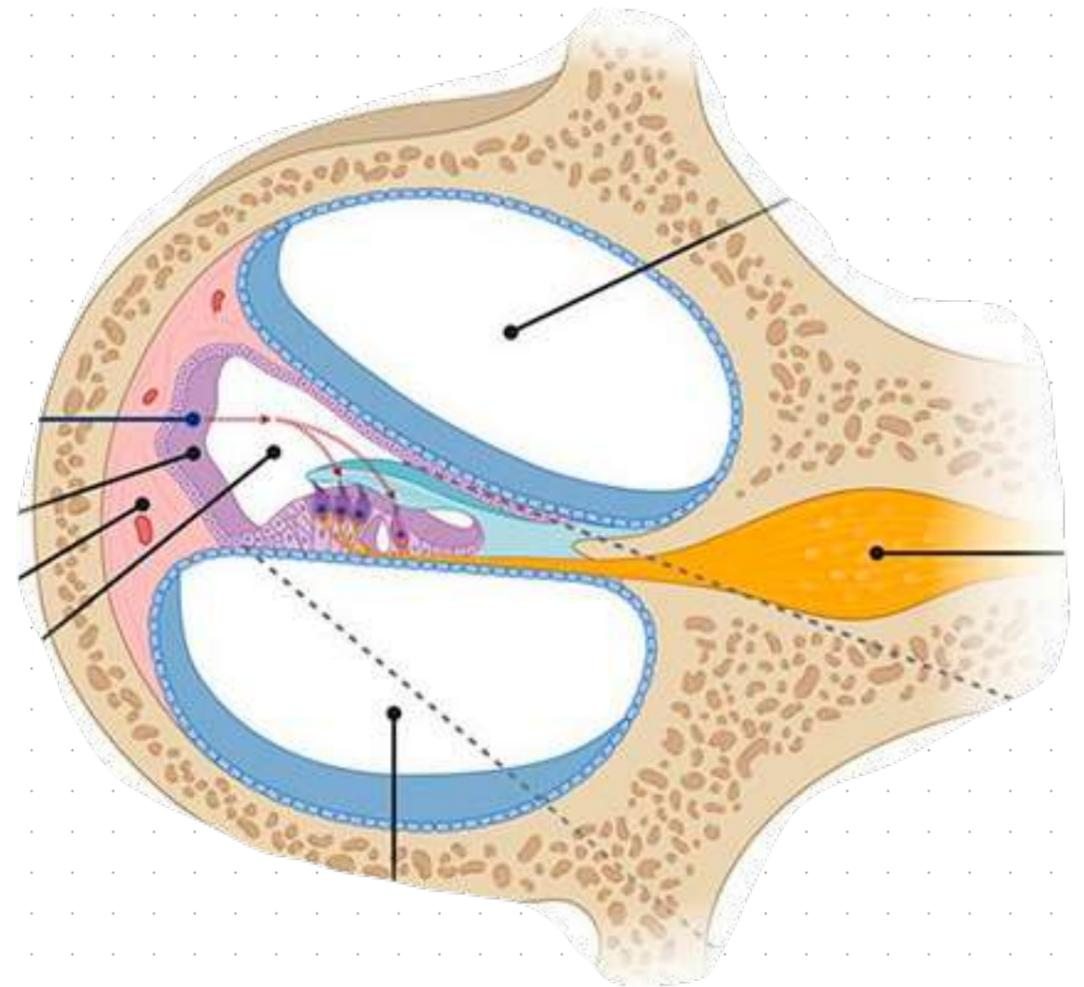

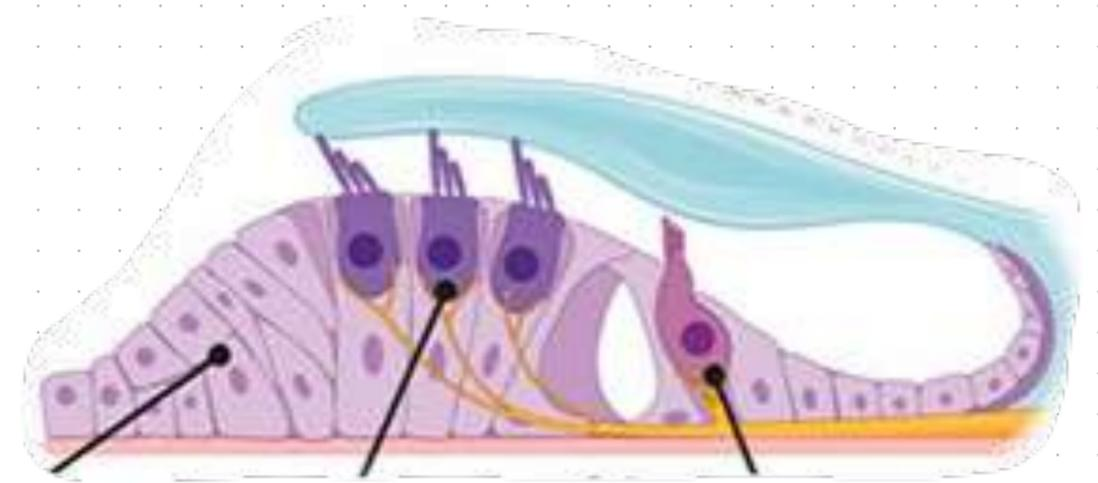

# CALEA AUDITIVĂ

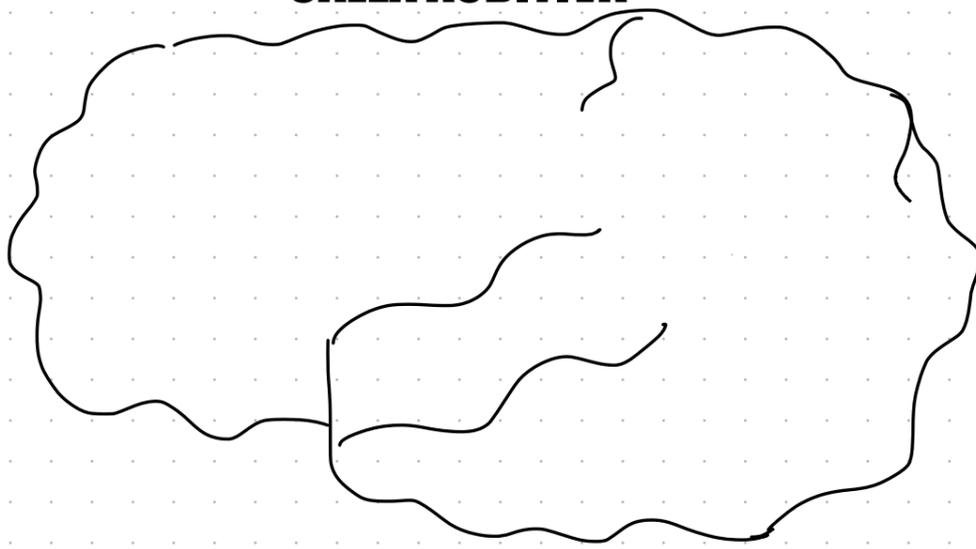

ADMITERE MEDICINĂ

TIPS & TRICKS

Corpul geniculat **MEDIAL**:  
**muzică** → stație pe calea auditivă



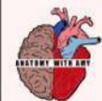

ADMITERE MEDICINĂ

TIPS & TRICKS



coliculi cvadrigemeni **SUPERIORI** → **OCHI**  
cale vizuală  
coliculi cvadrigemeni **INFERIORI** → **URECHI**  
cale auditivă



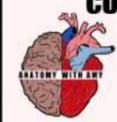

# CALEA VESTIBULARĂ

