[ ]

[ ]



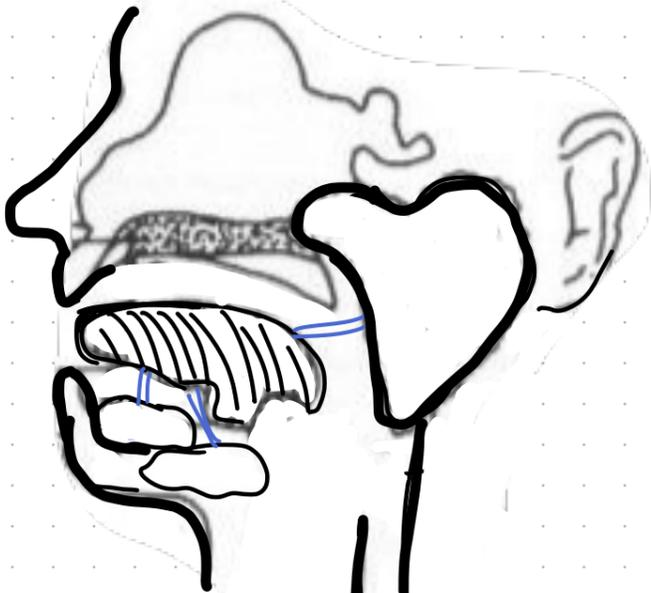

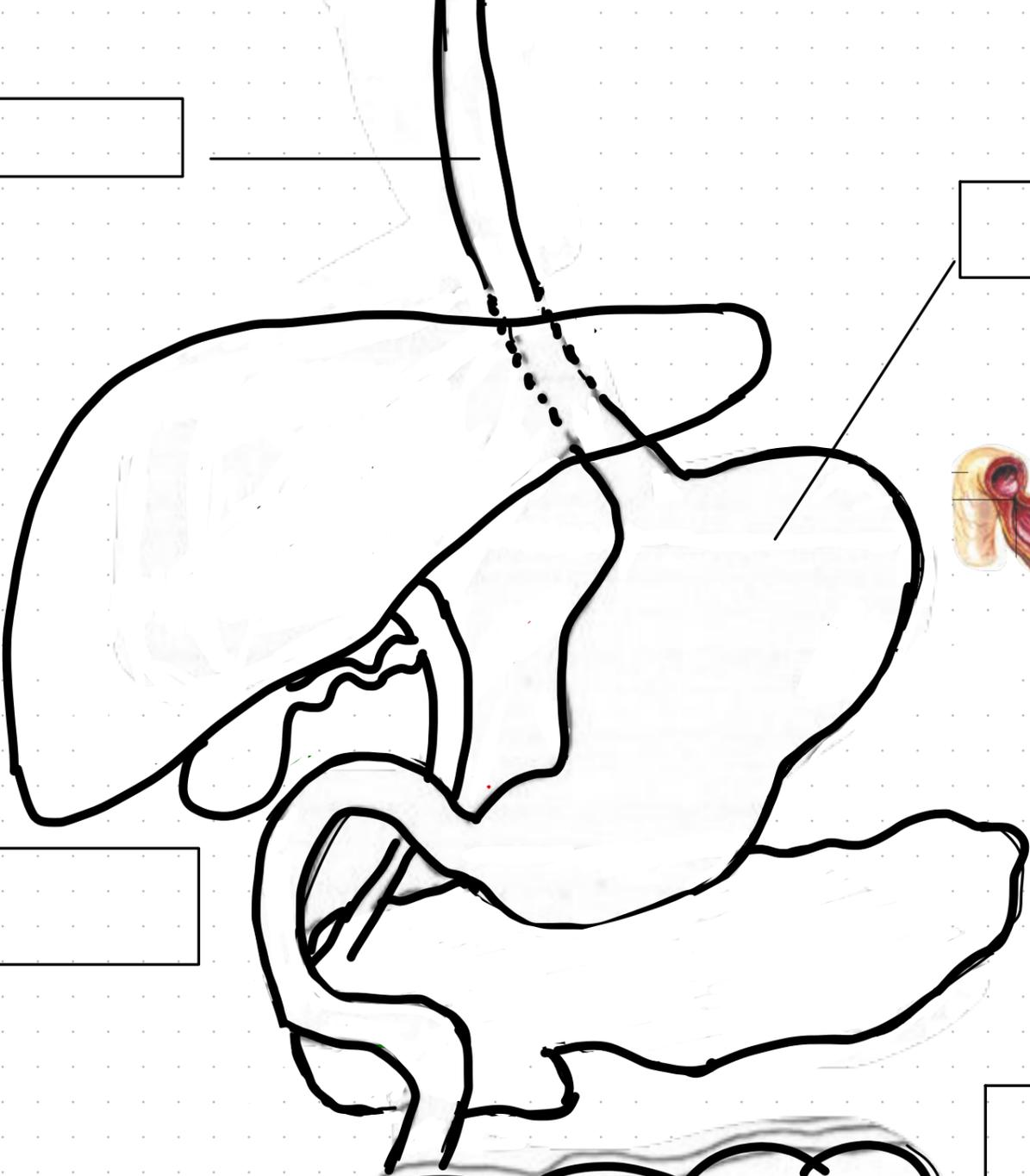

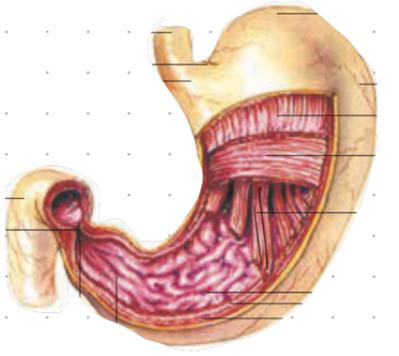

[ ]

[ ]

[ ]

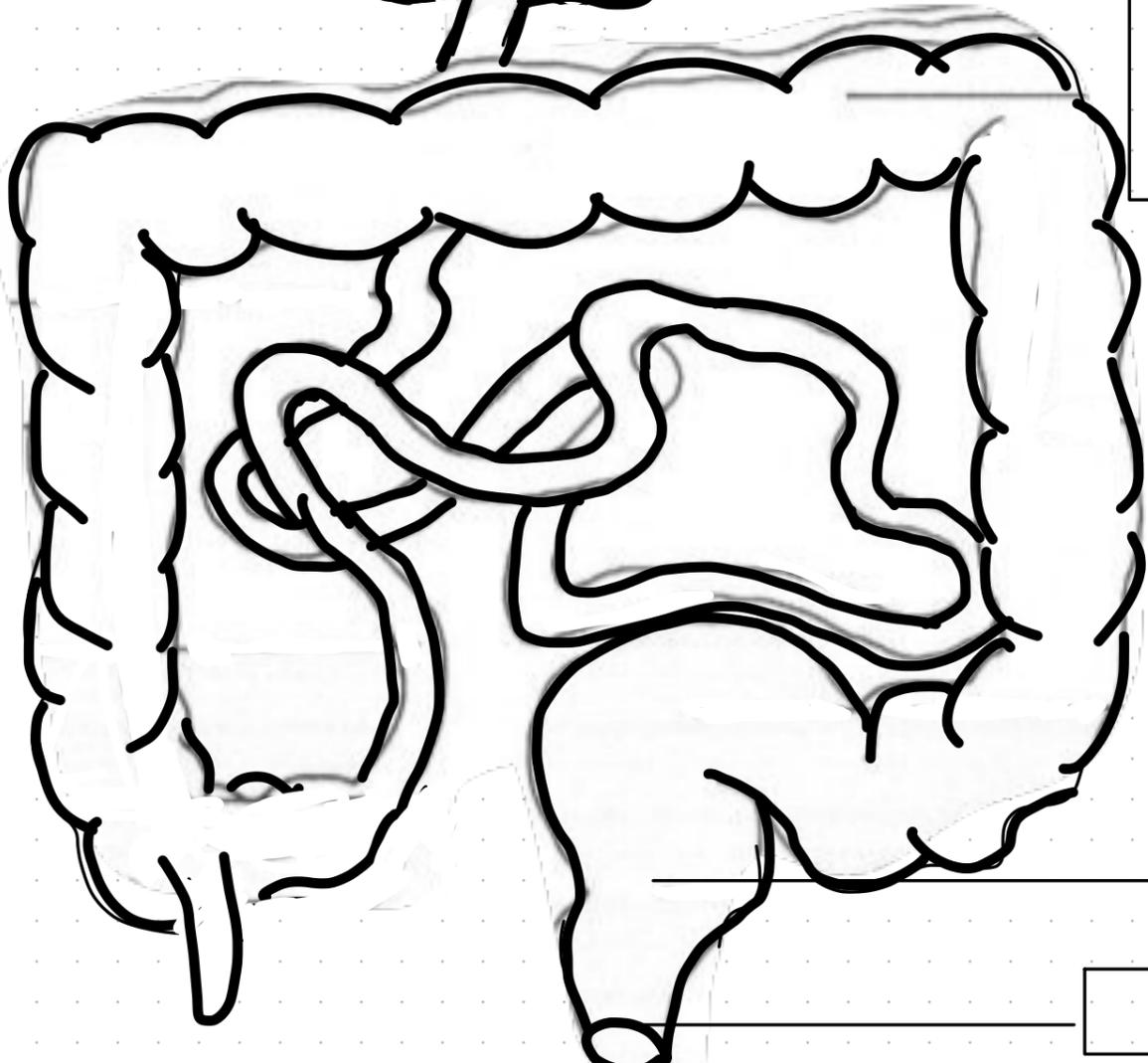

[ ]

[ ]

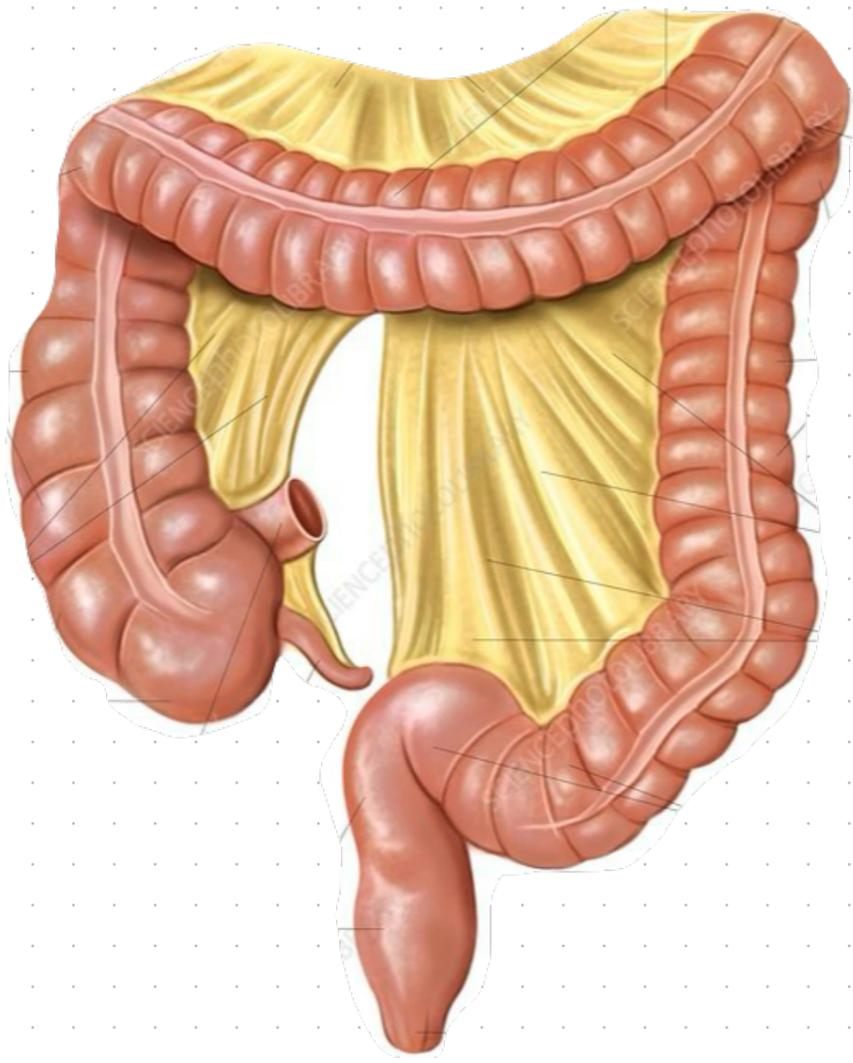

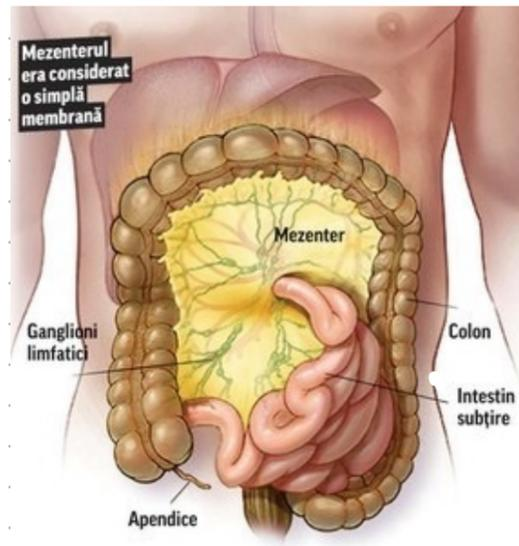

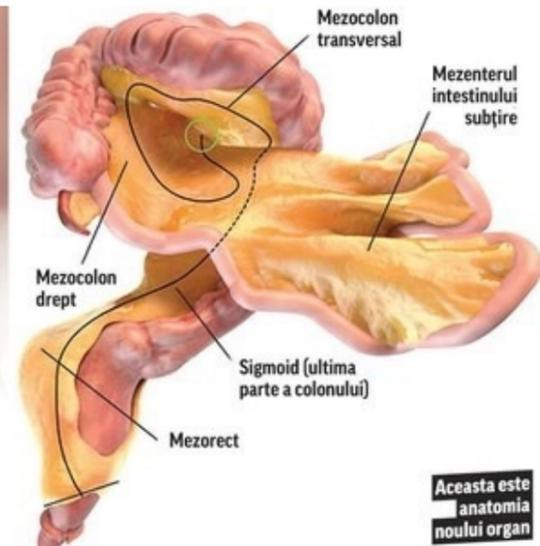

Aceasta este anatomia noului organ

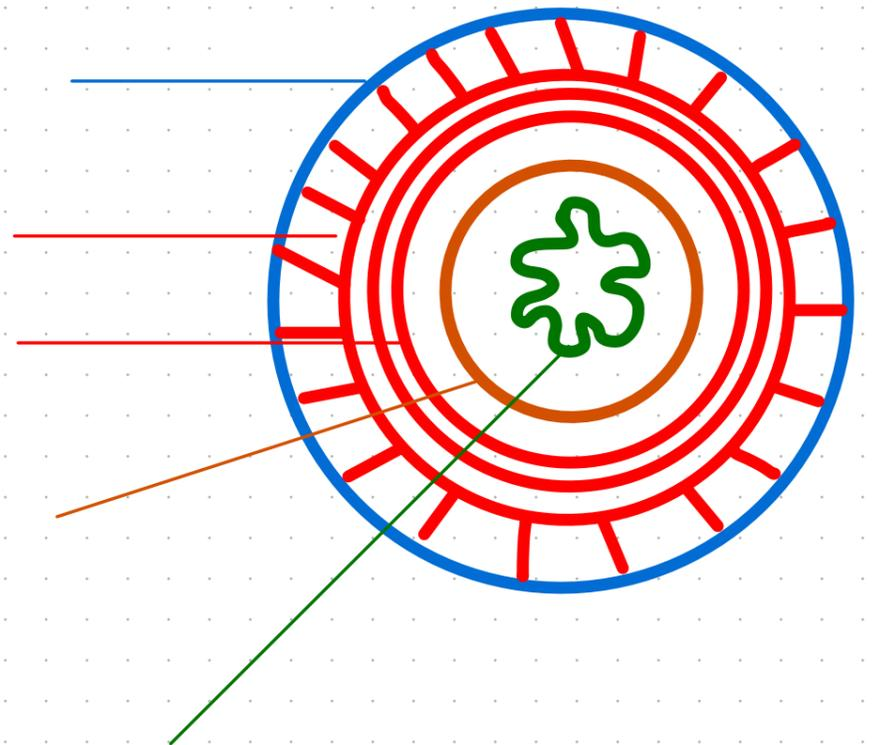

# ANATOMIE FICAT



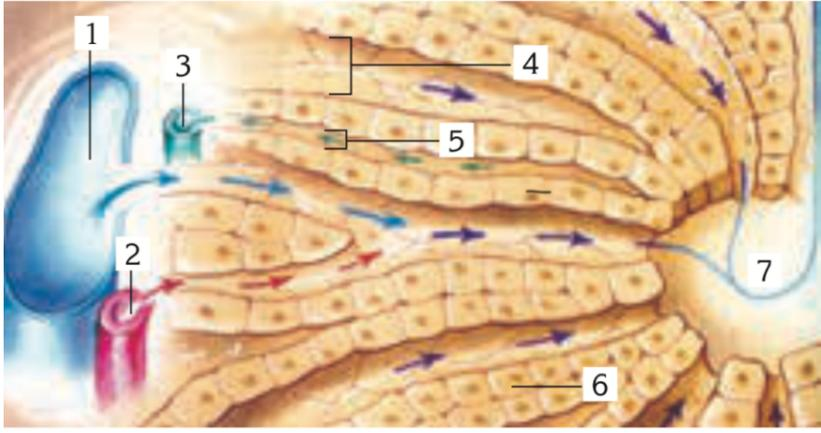

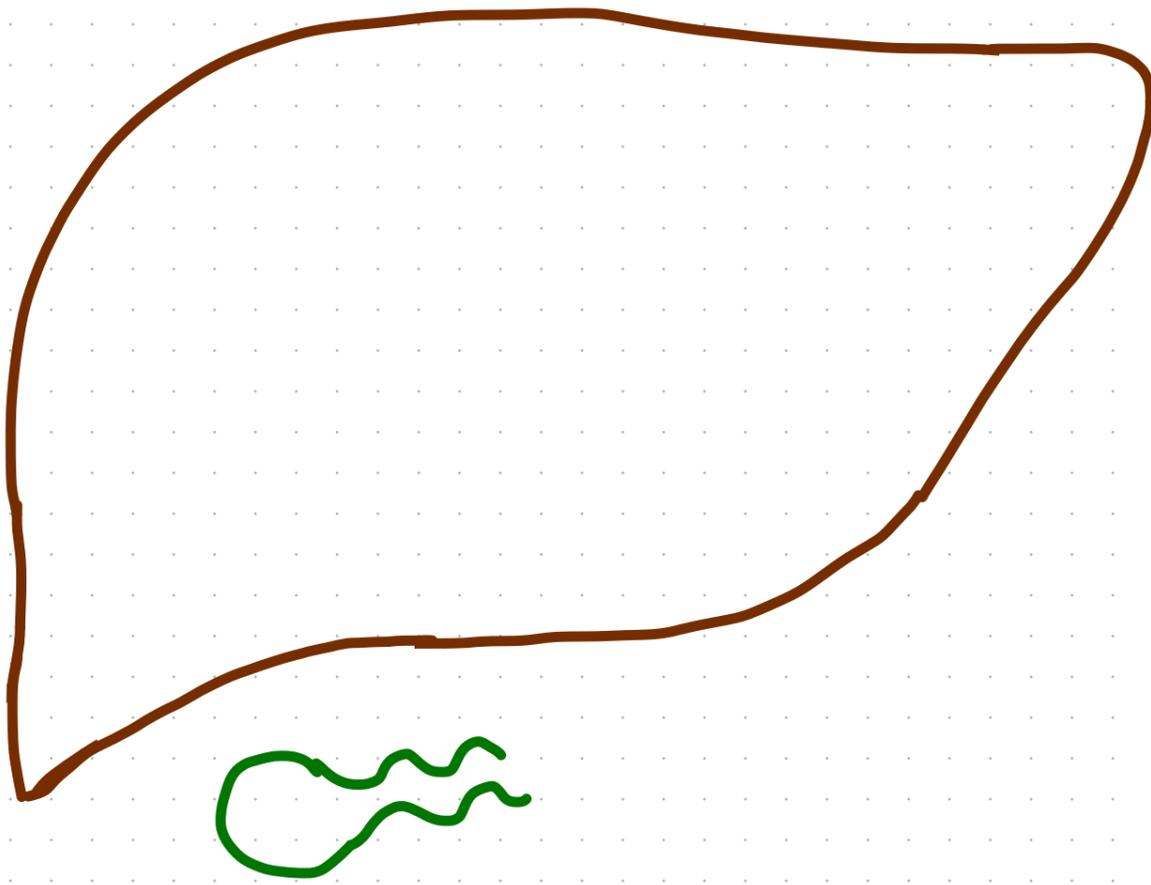

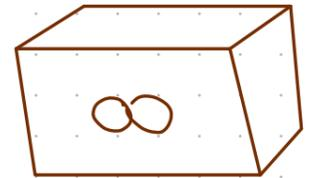

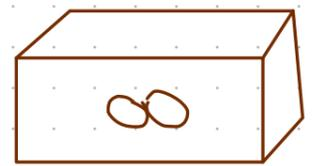

# ANATOMIE INTESTIN SUBȚIRE



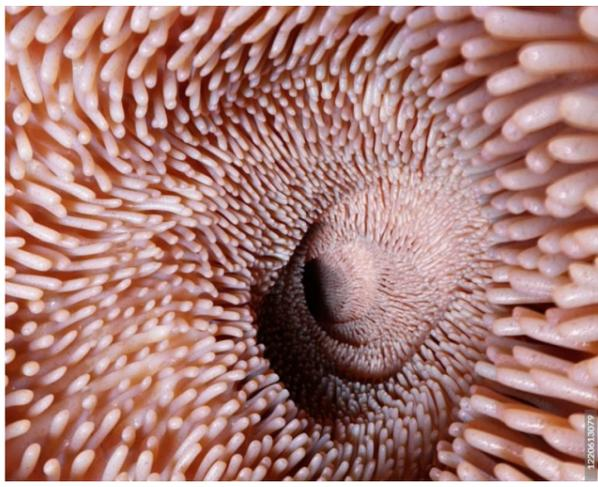

Regions of the small intestine



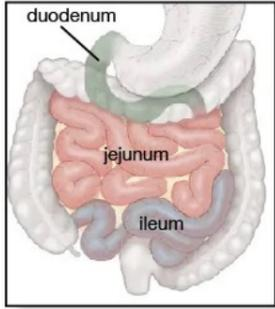

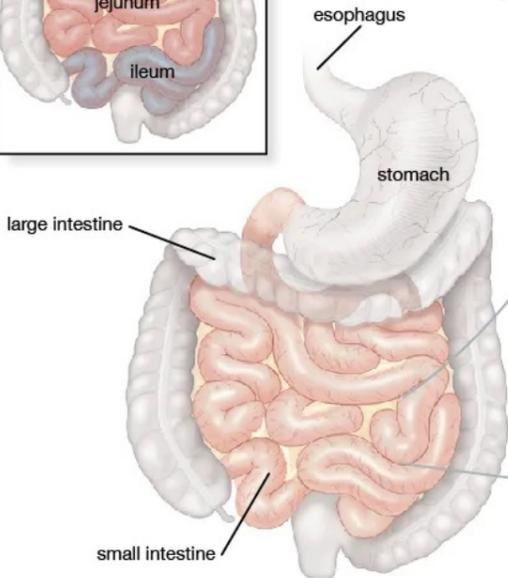

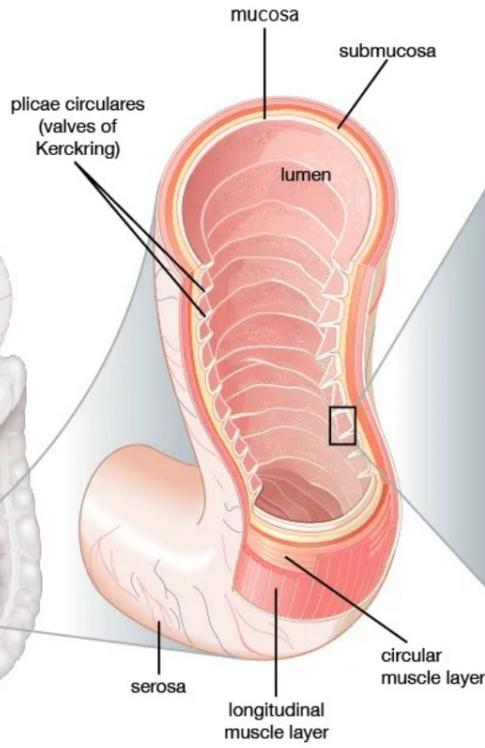

Enlargement of plicae circulares



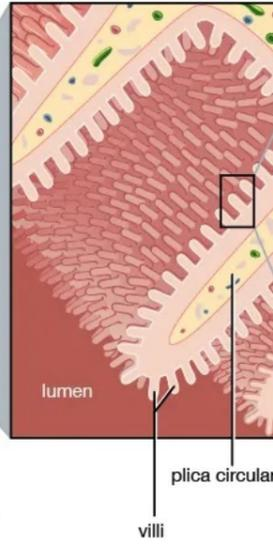

Structure of a villus



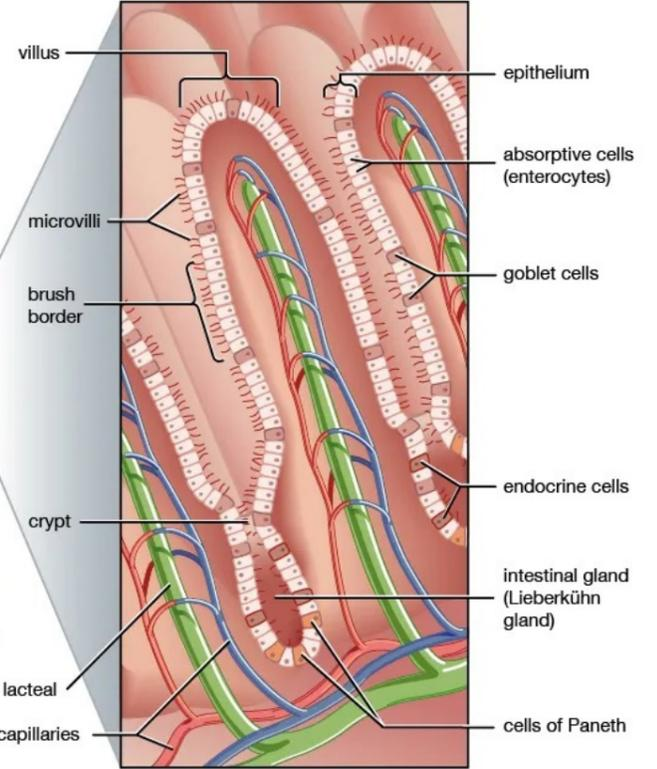

© 2014 Encyclopædia Britannica, Inc.

