ANATOMIE SISTEM CARDIOVASCULAR

INIMA





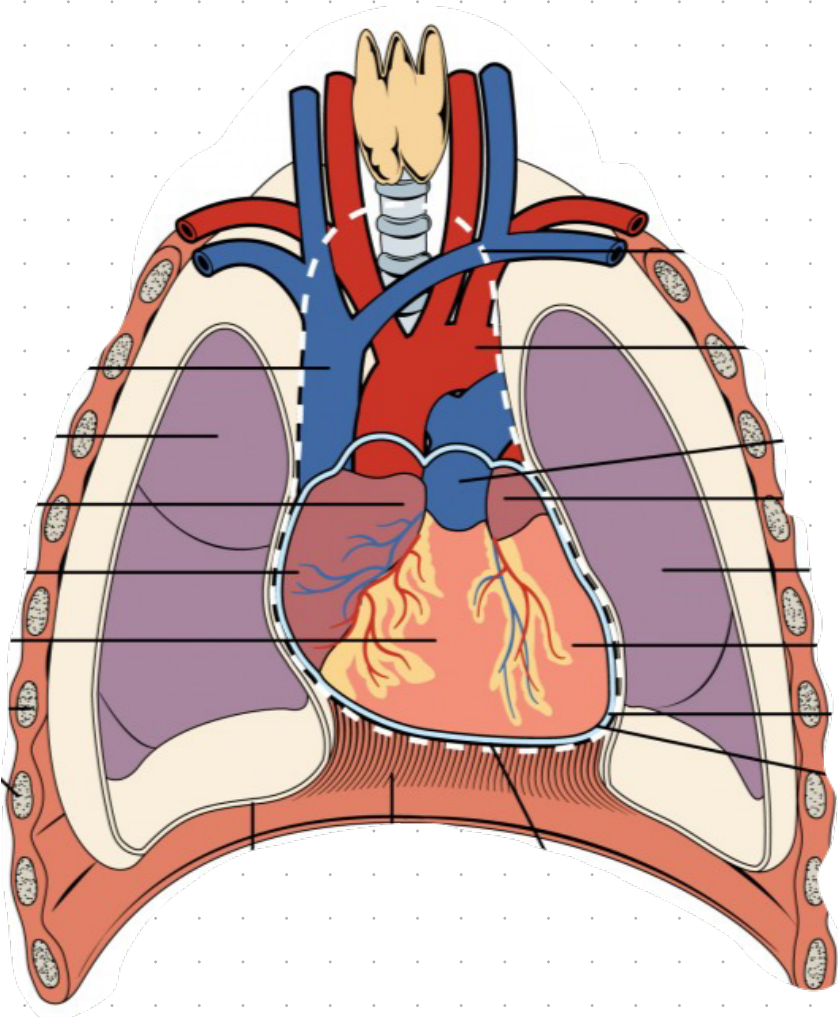

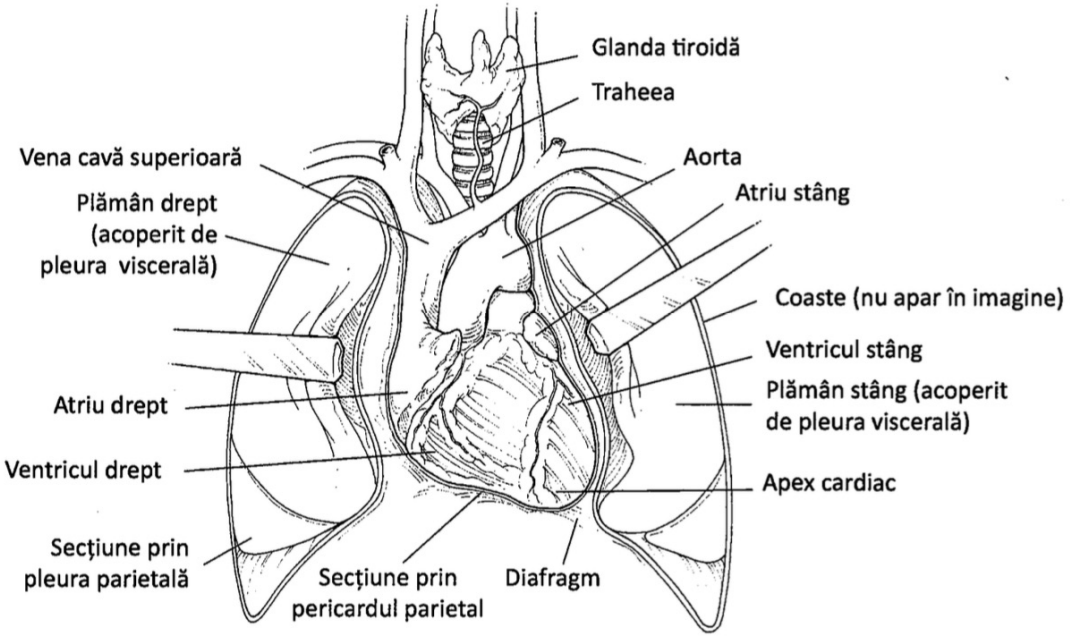

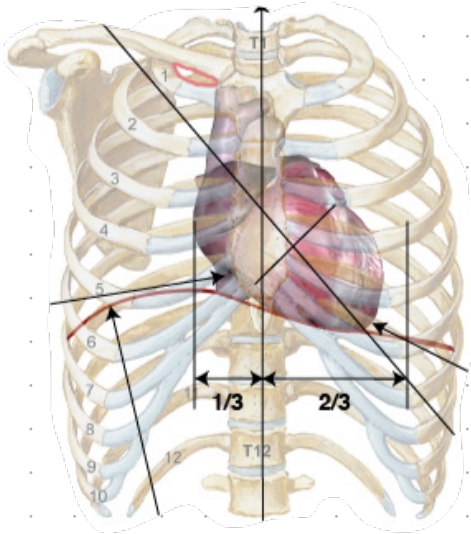

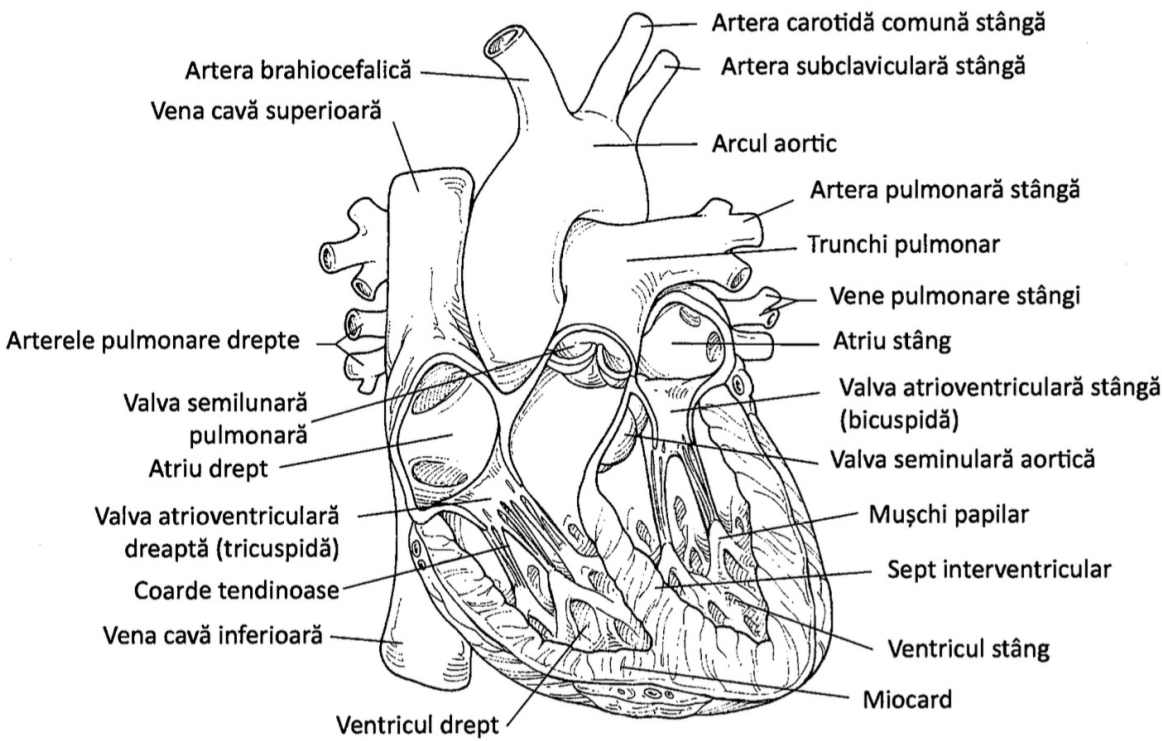

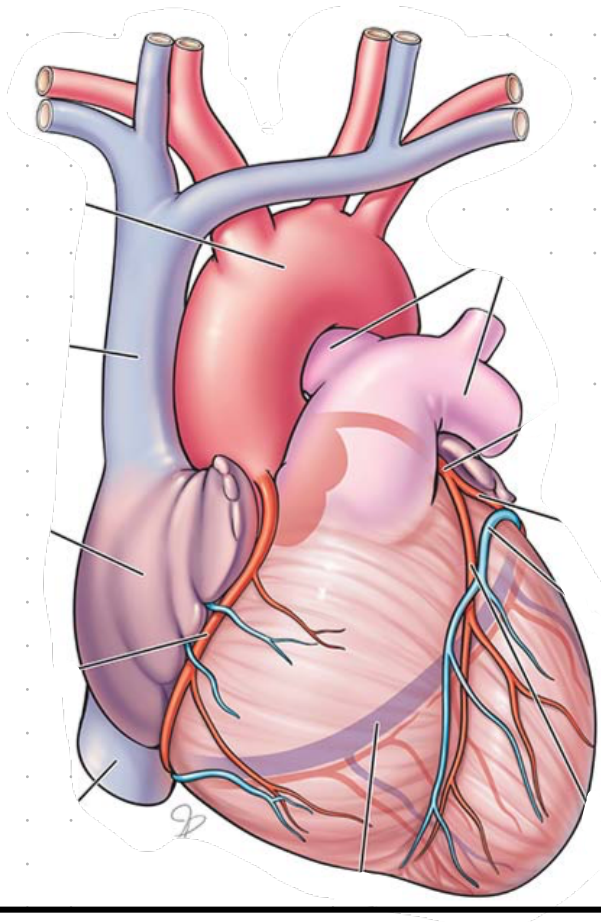

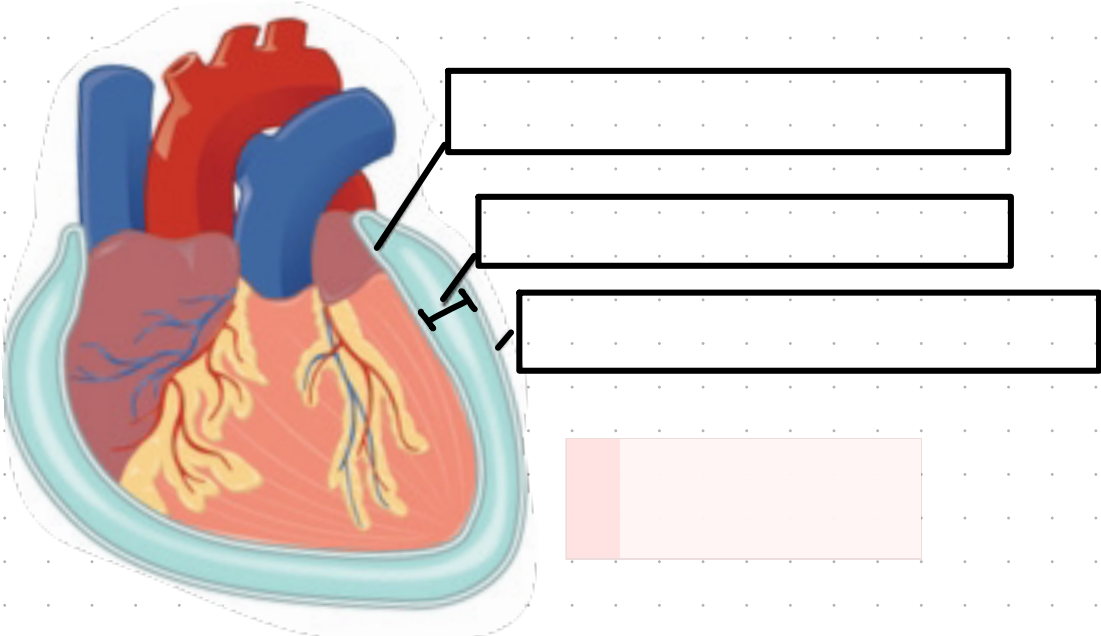

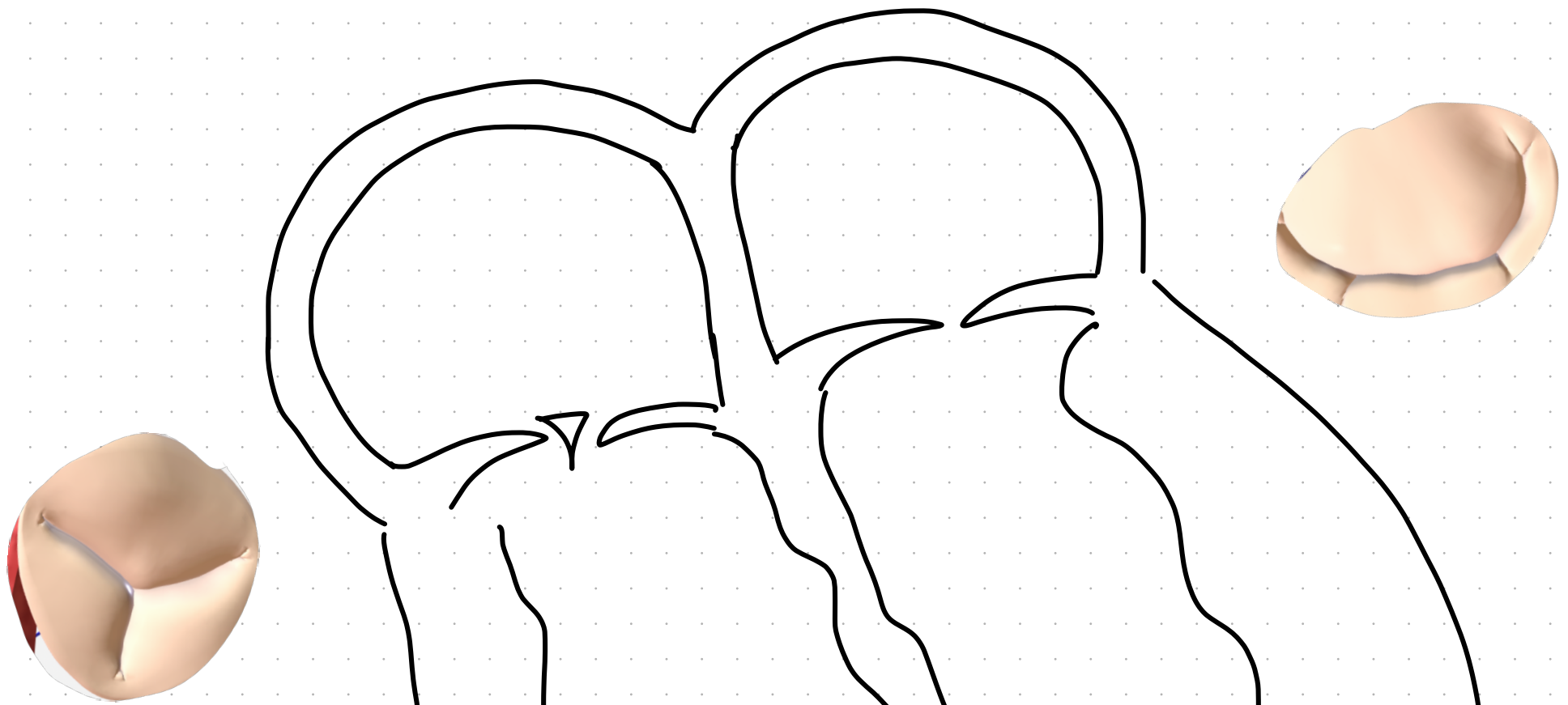

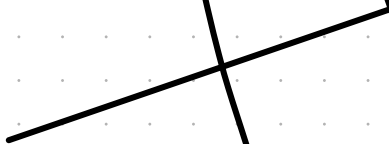

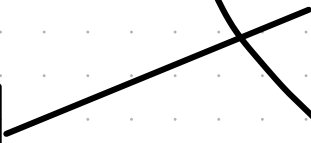

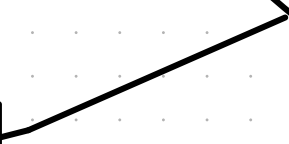

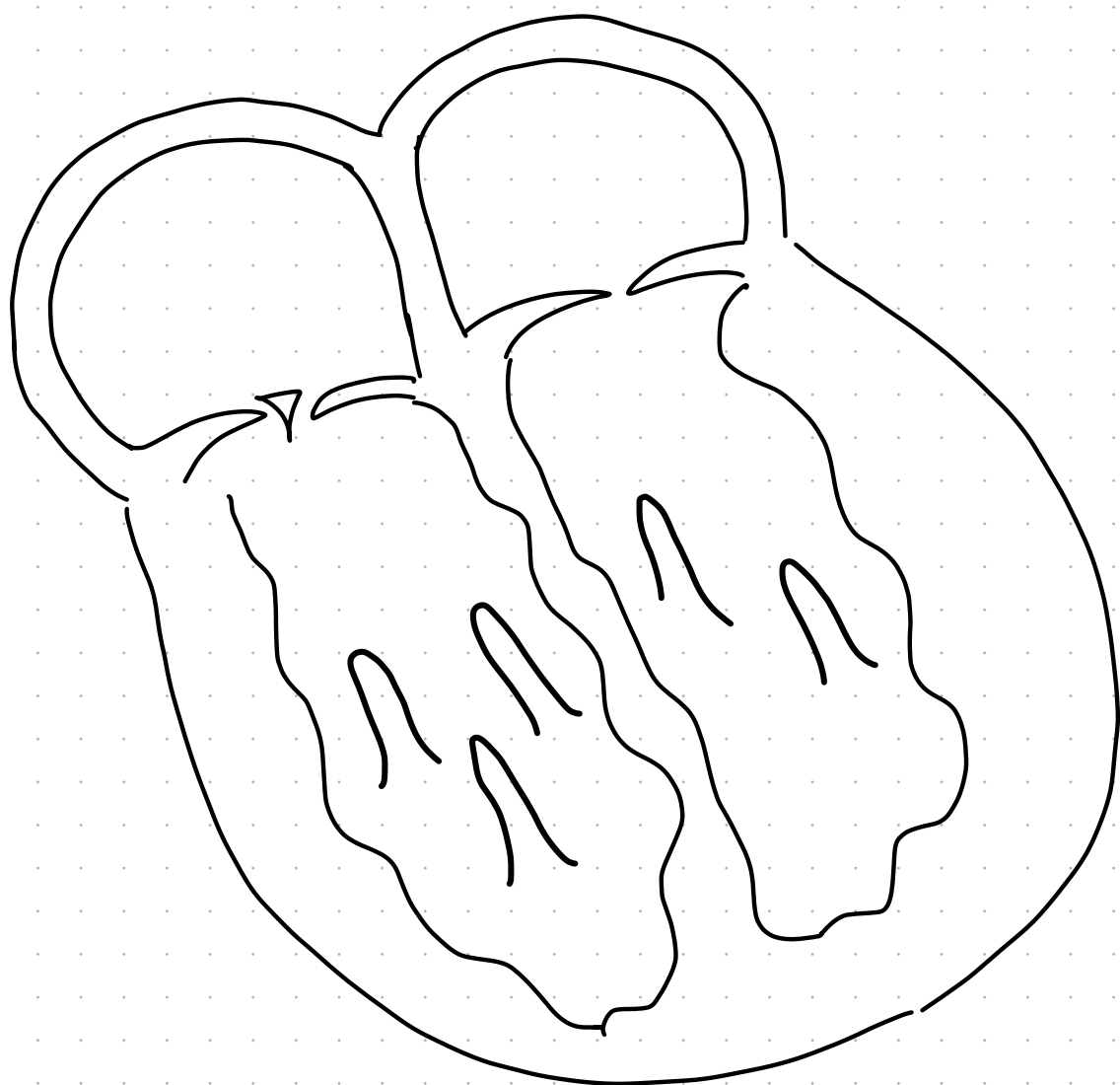

VALVE CARDIACE



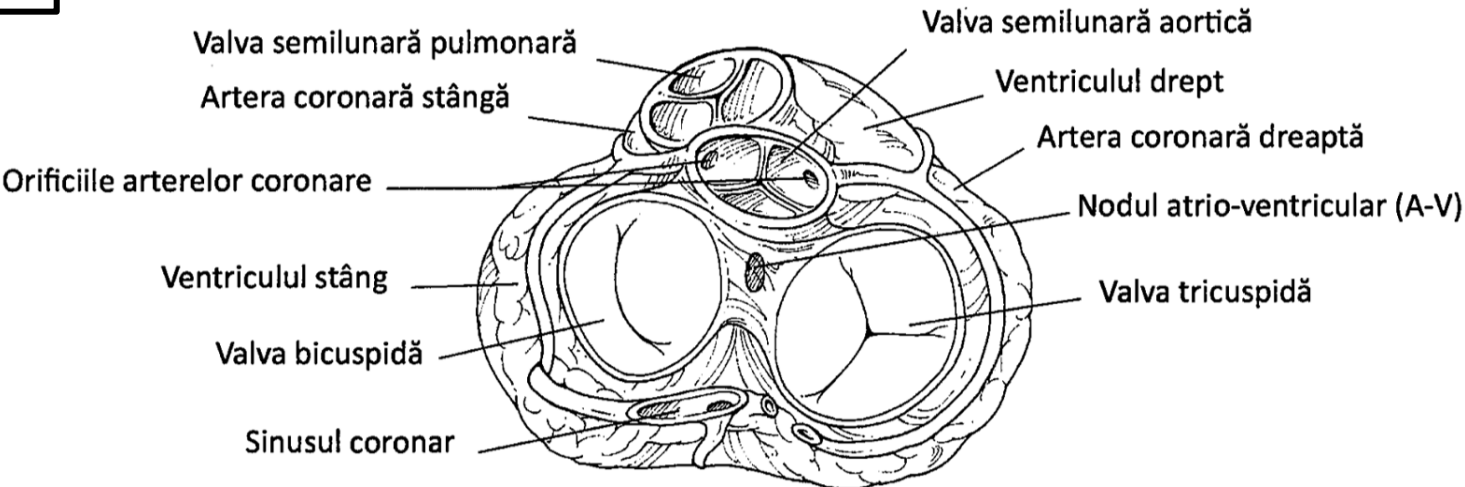

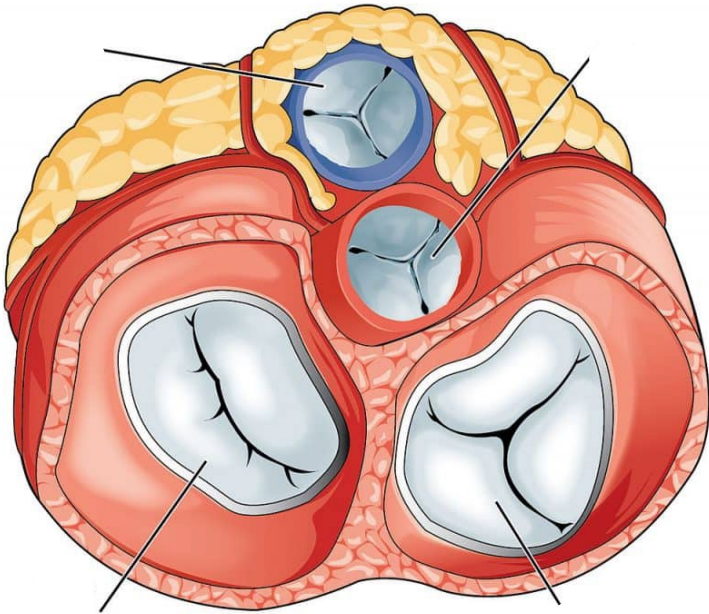

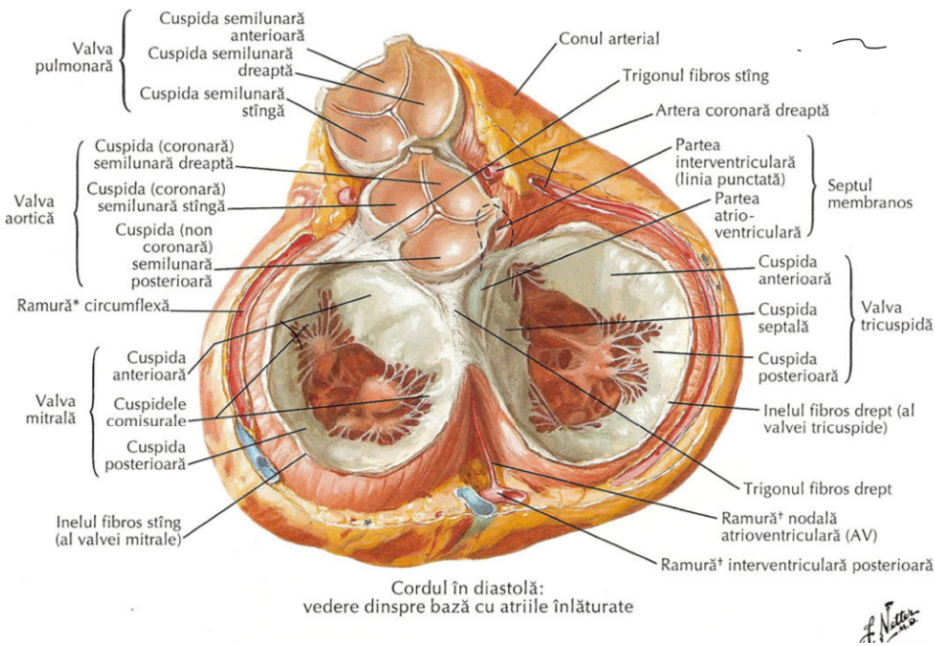

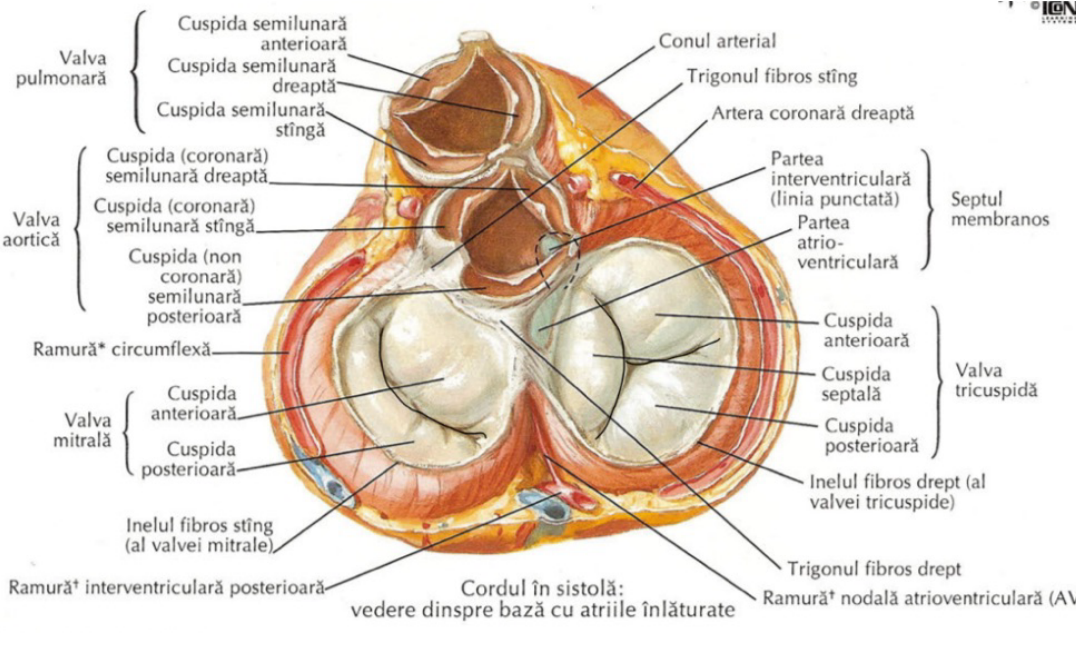

ZGOMOTE CARDIACE



CIRCULAȚIA SISTEMICĂ ȘI PULMONARĂ



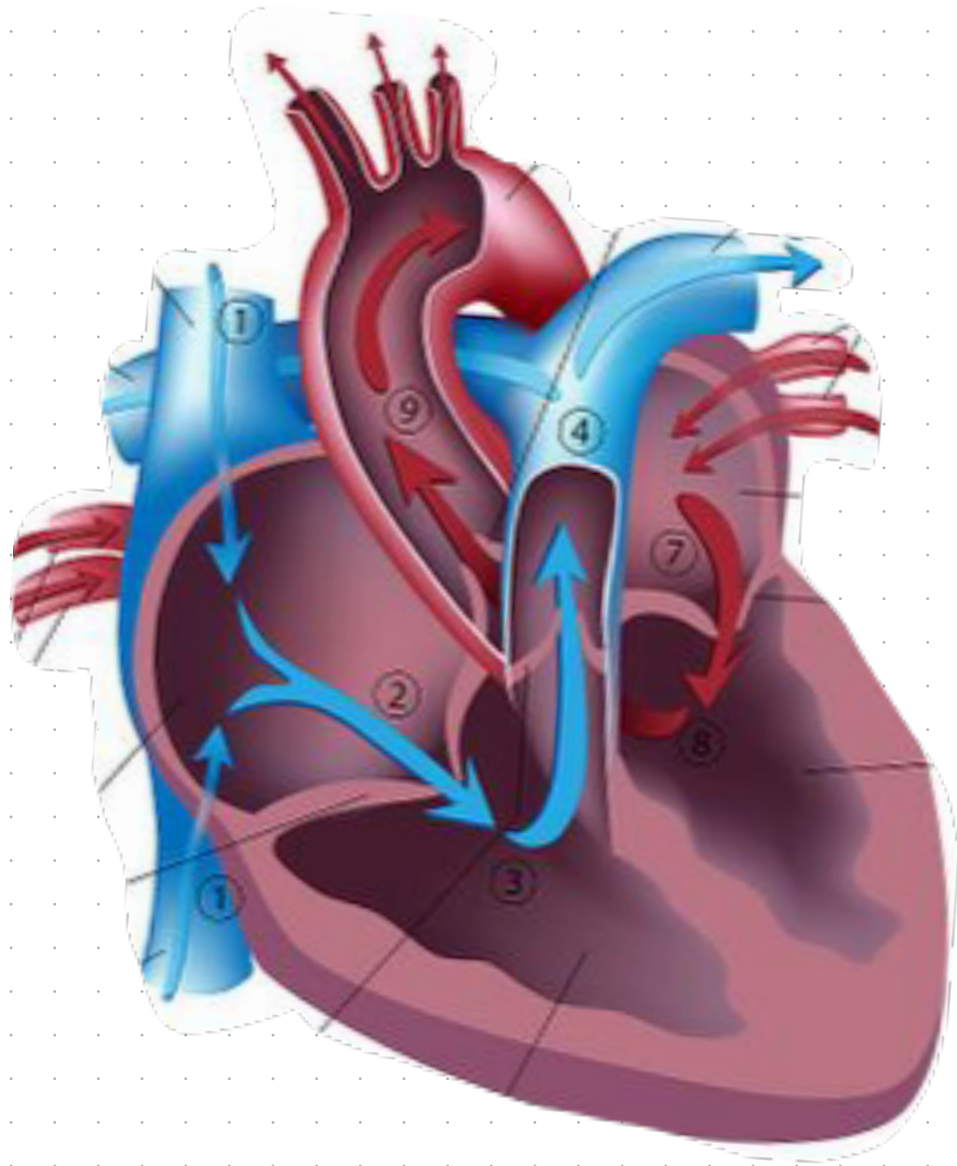

CIRCULAȚIA CORONARIANĂ

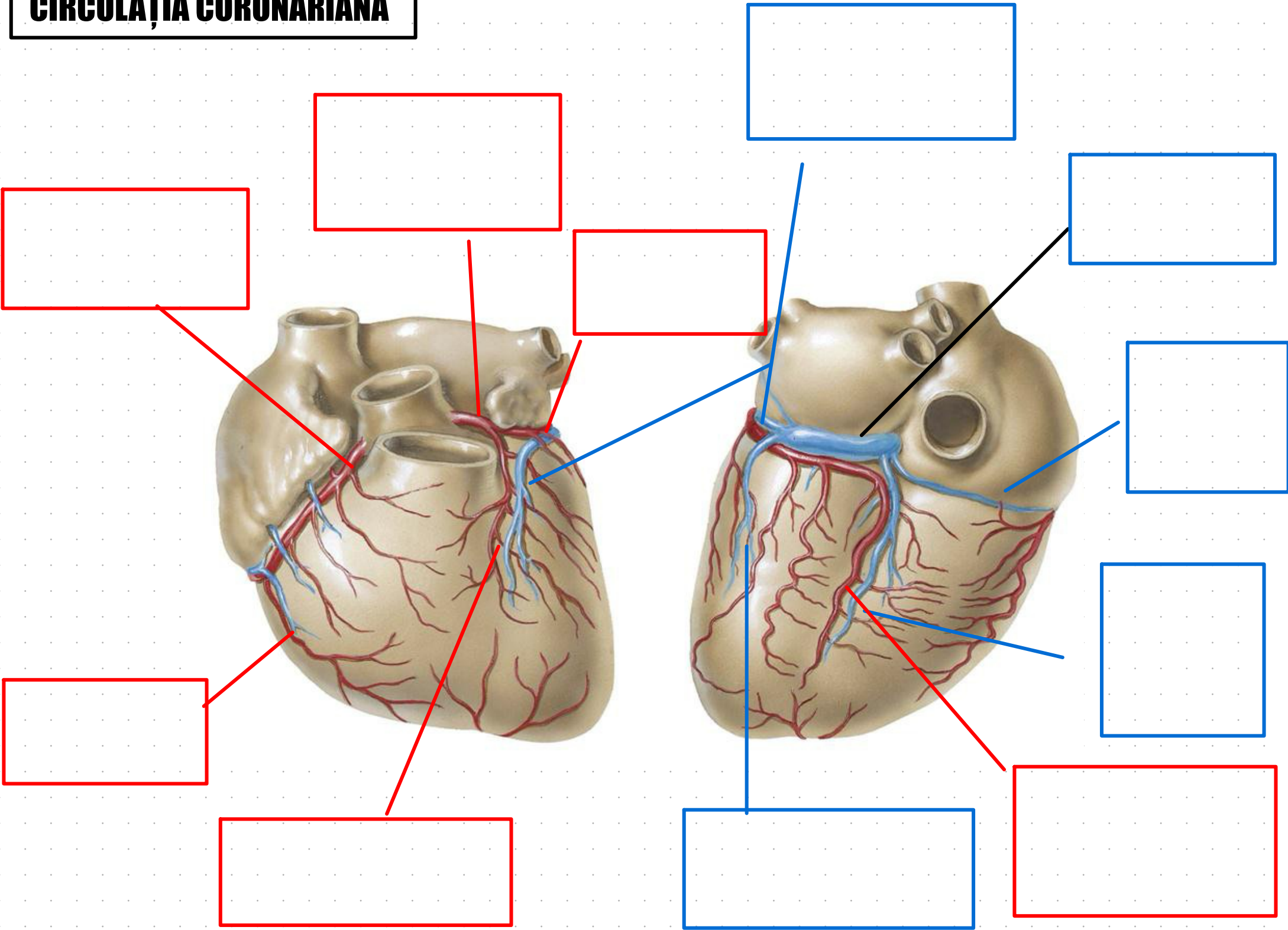

SISTEMUL EXCITO-CONDUCTOR



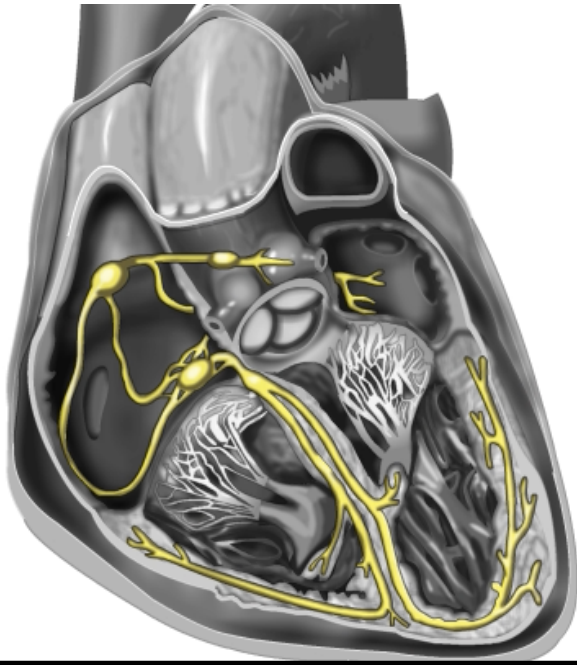

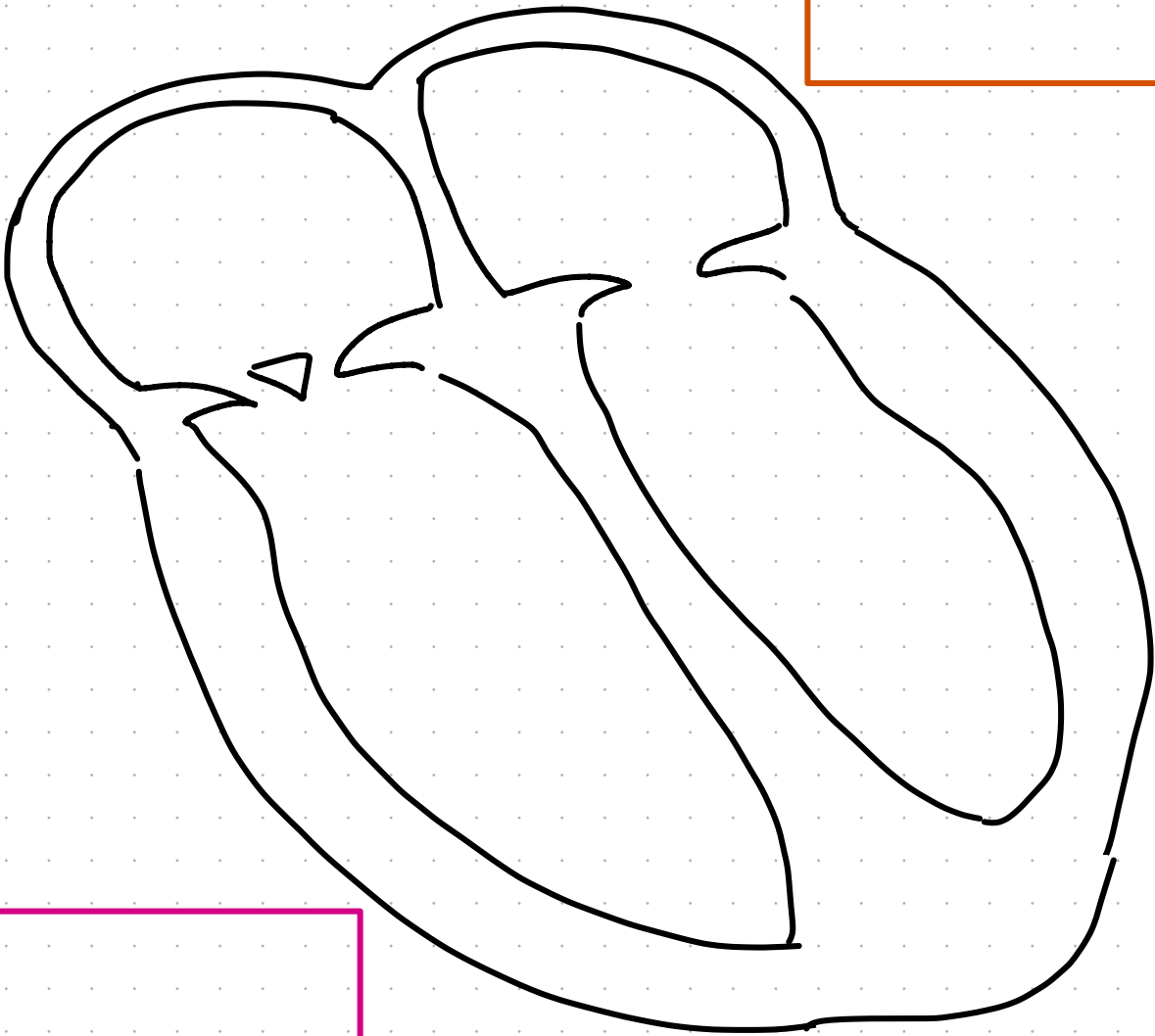

VASE SANGUINE





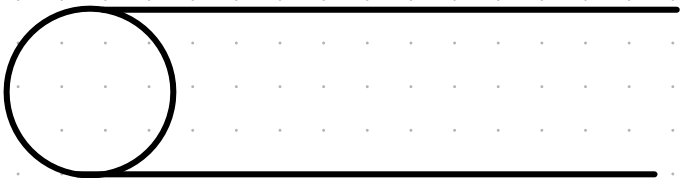

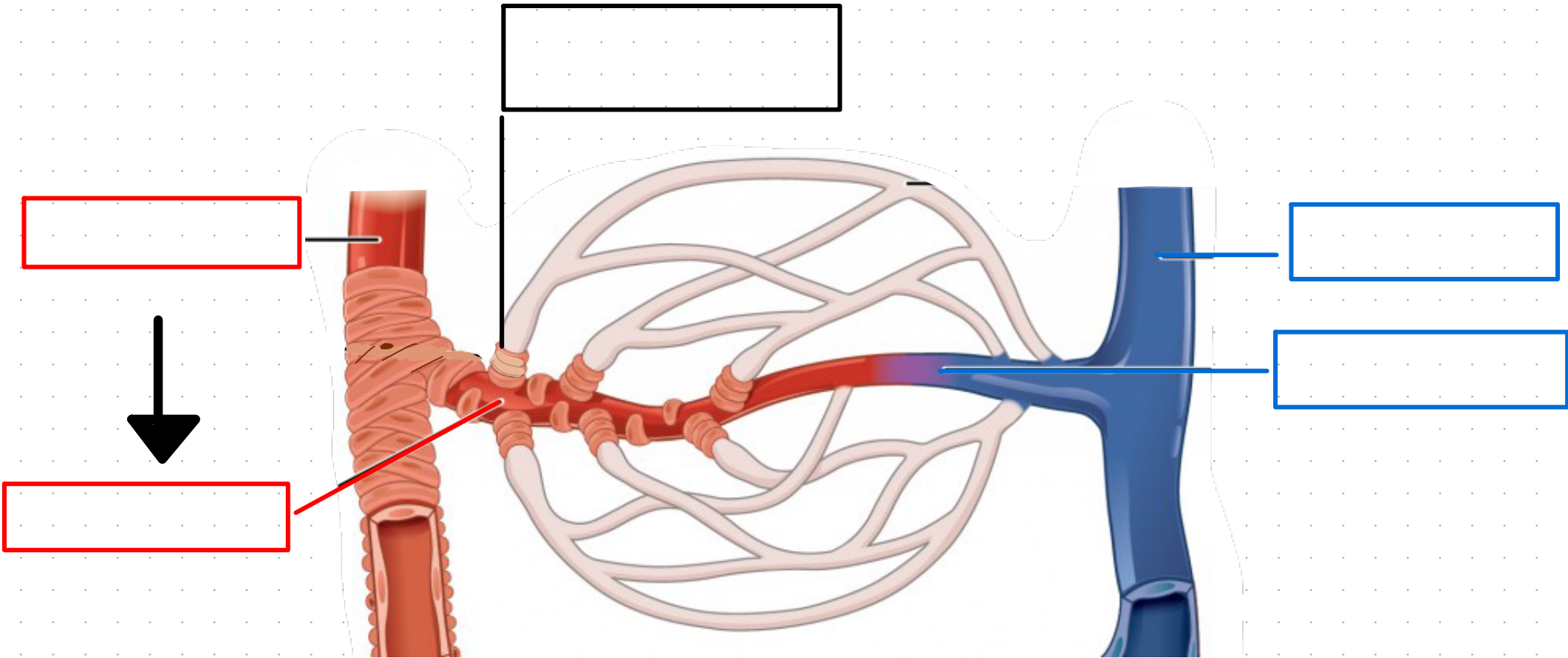

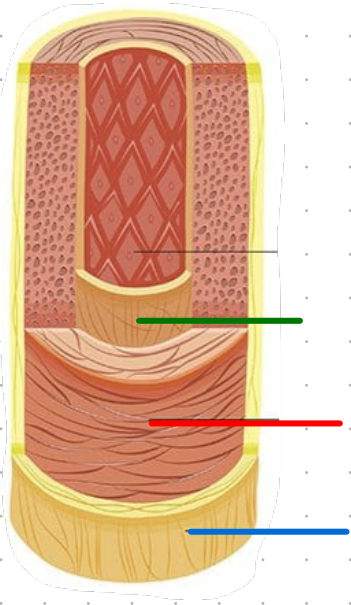

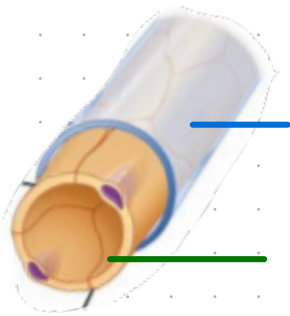

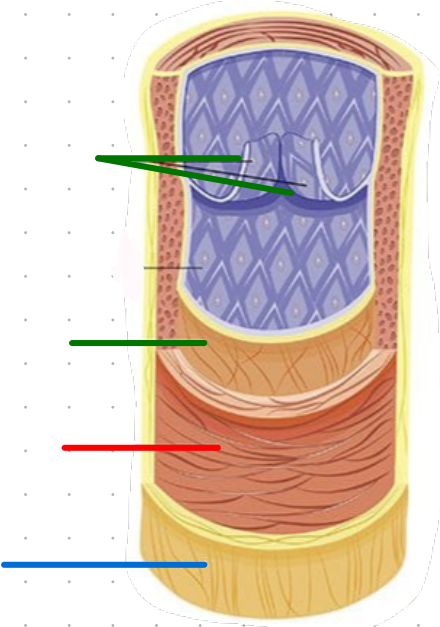

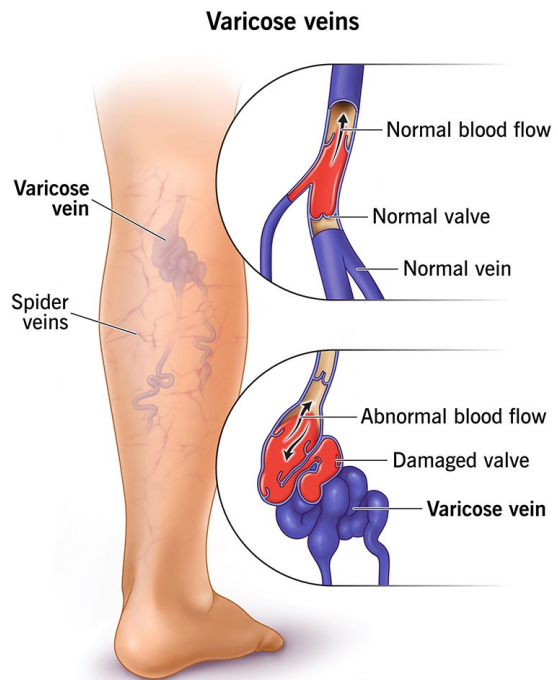

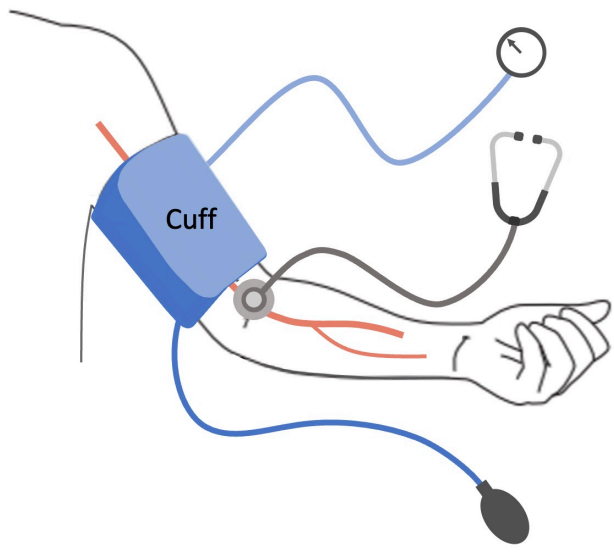

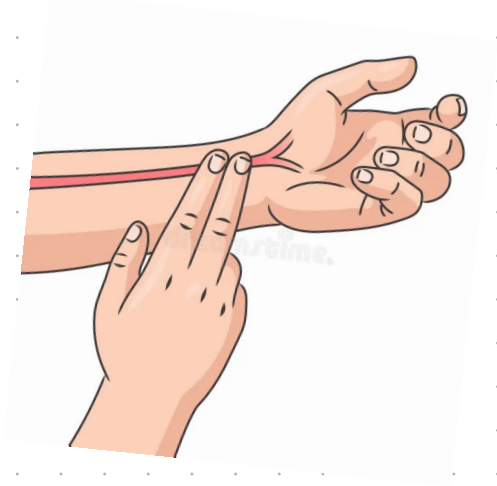

CIRCULAȚIA SISTEMICĂ

