[Empty box for labeling]



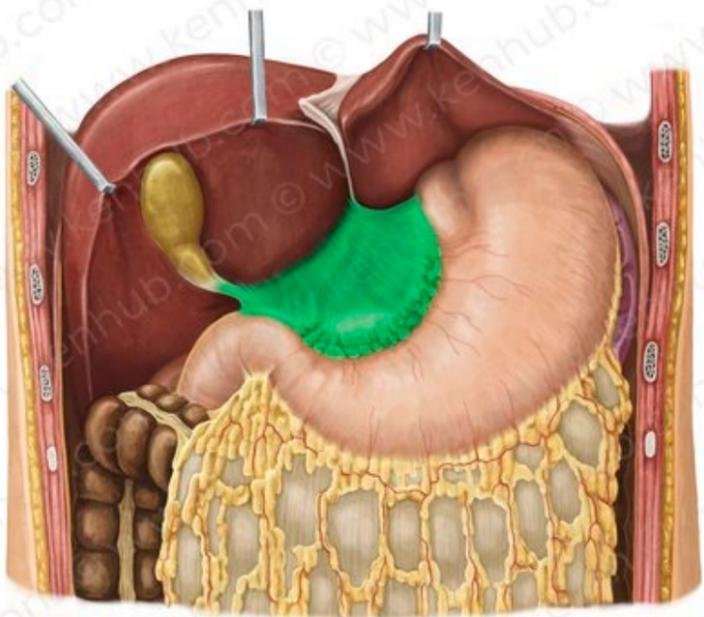

© www.kenhub.com
KEN HUB



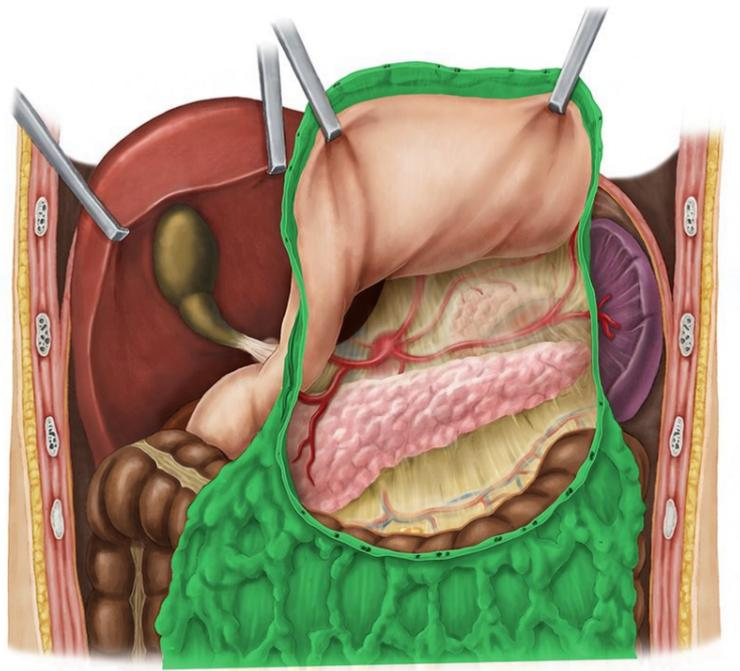

© www.kenhub.com
KEN HUB



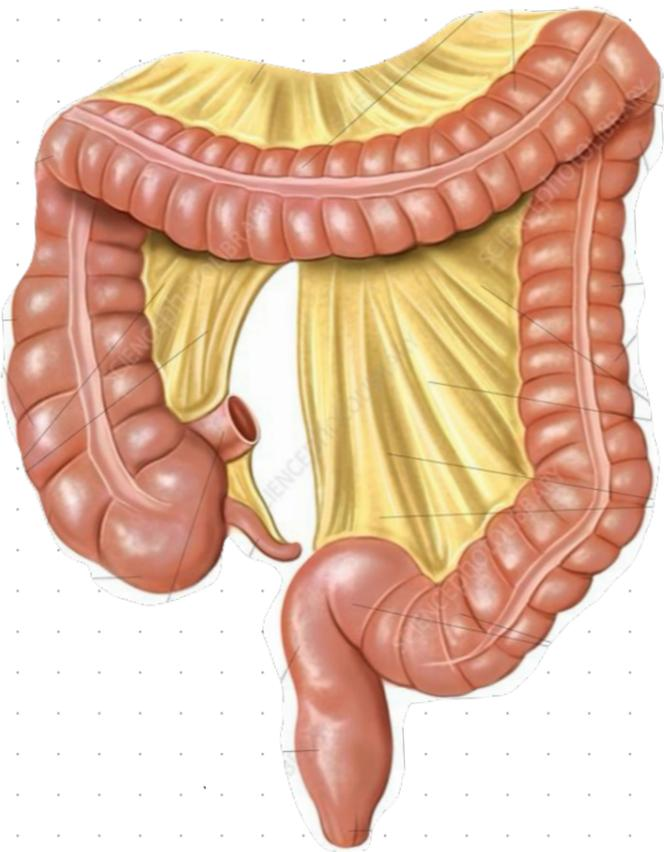

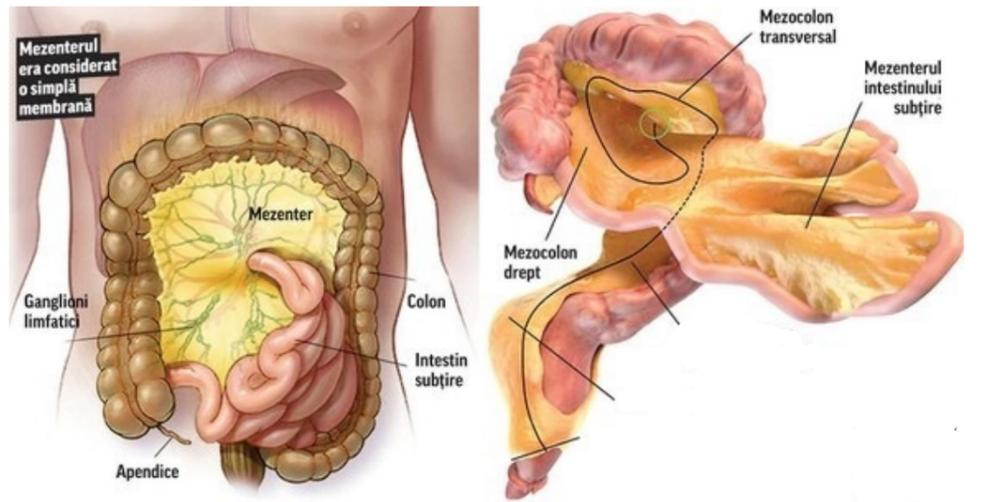

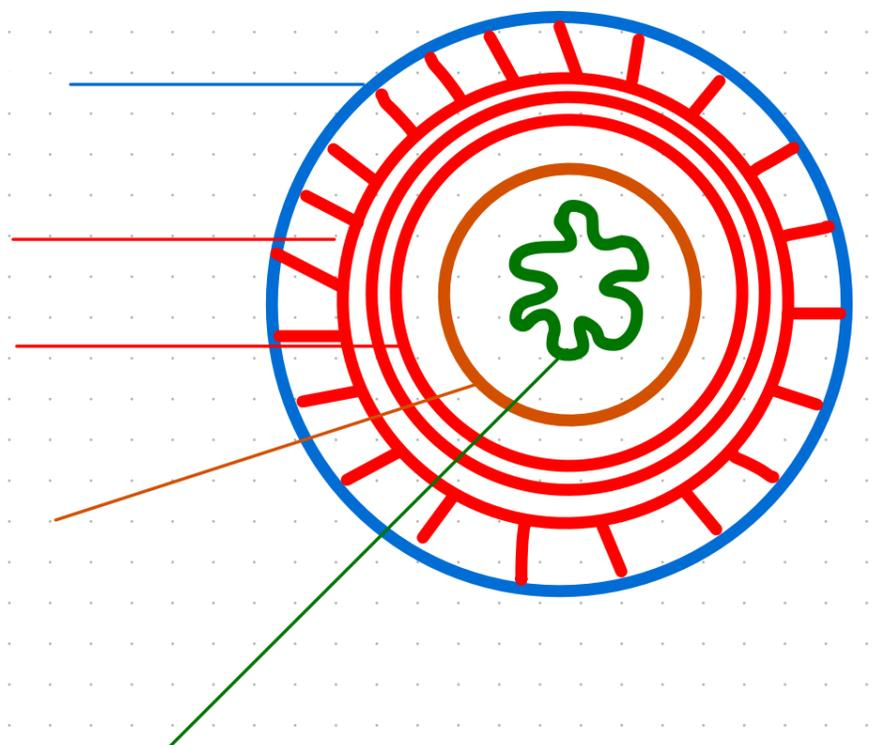

ANATOMIE FICAT



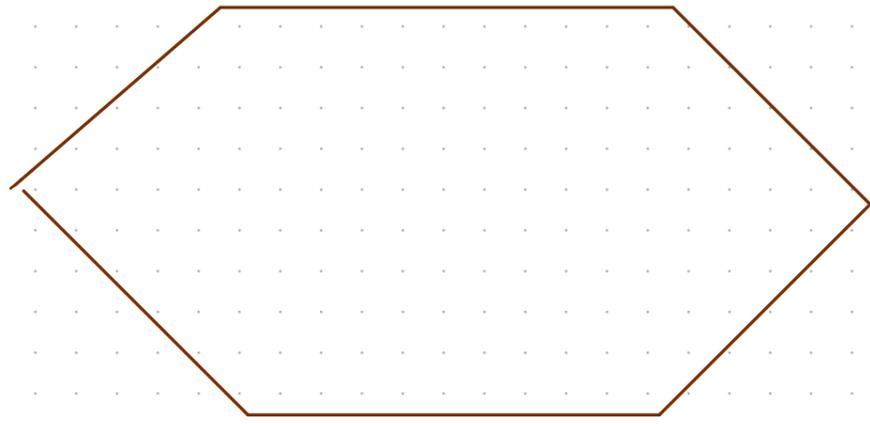

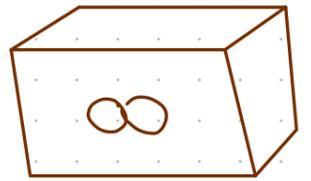

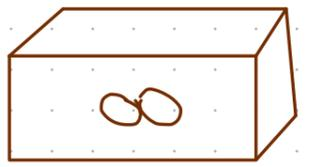

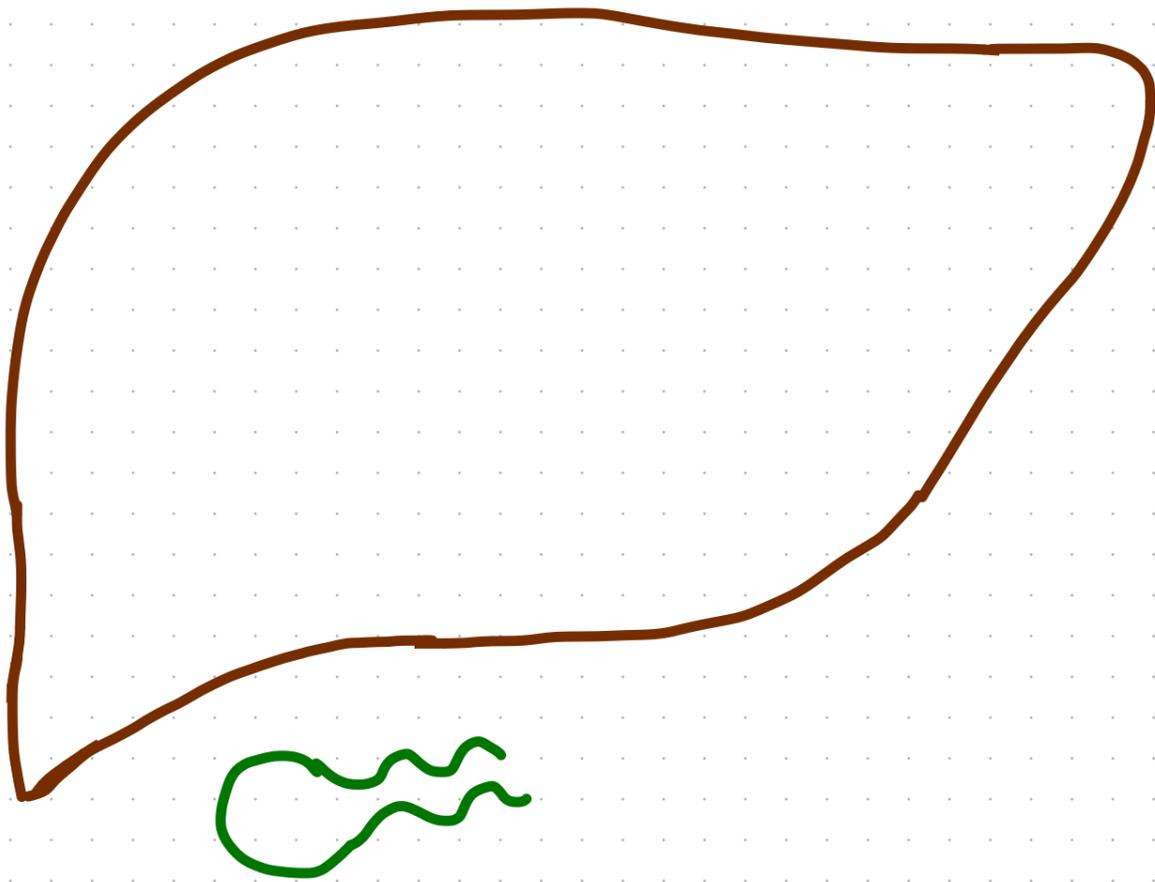

ANATOMIE INTESTIN SUBȚIRE



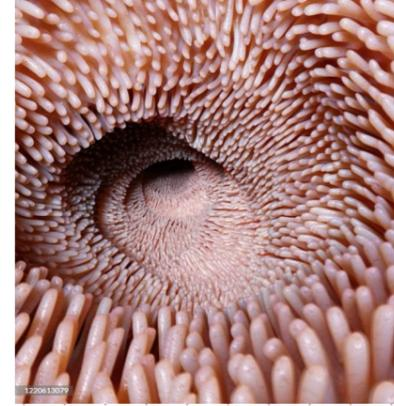

Regions of the small intestine



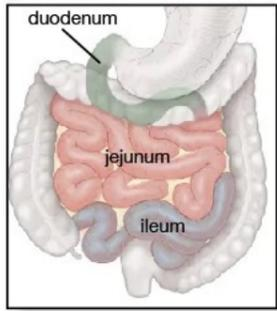

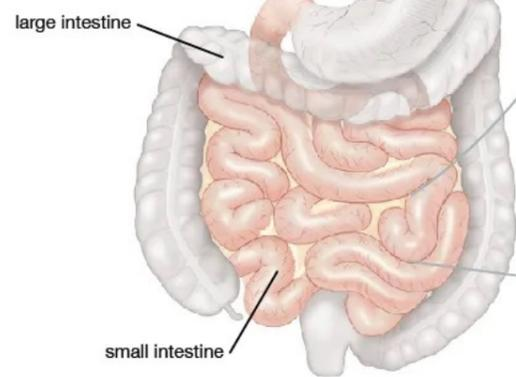

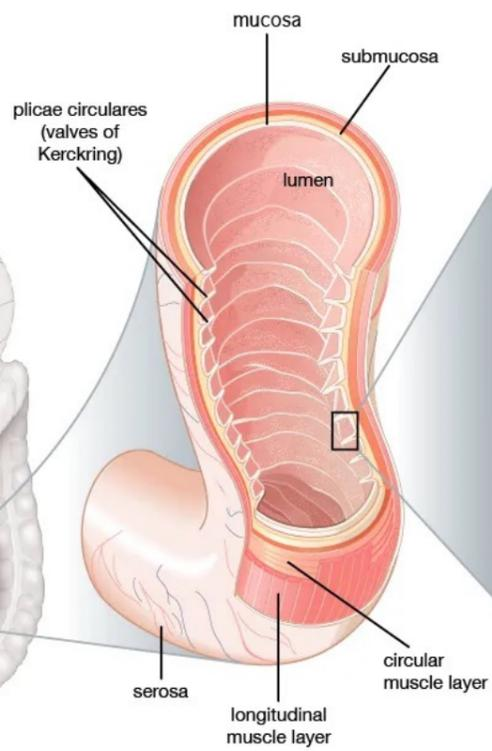

Enlargement of plicae circulares



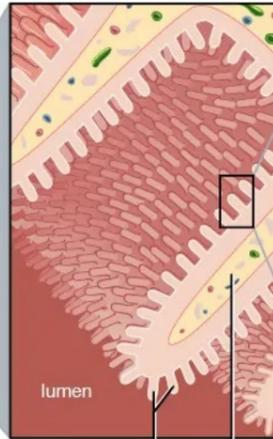

Structure of a villus



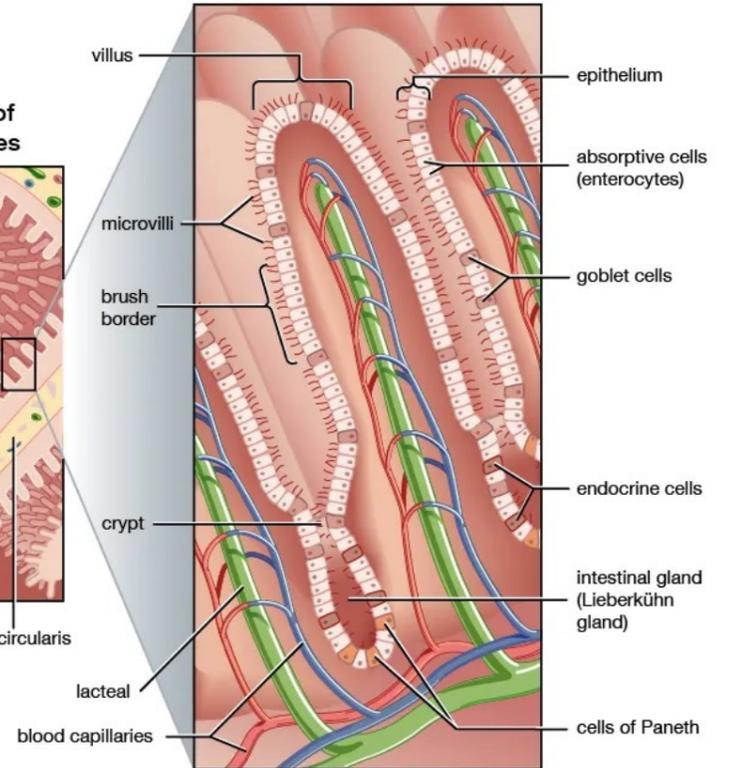

© 2014 Encyclopædia Britannica, Inc.

